

#### **RESEARCH ARTICLE**

# Is poor oral health a risk factor for idiopathic granulomatous mastitis?

Semih Sağlık <sup>1</sup>\*, Enver Ay <sup>2</sup>, Şilan Bilek Olgaç <sup>3</sup>, Necip Nas <sup>4</sup>, and Bilal Altunışık <sup>4</sup>

Idiopathic granulomatous mastitis (IGM) is a rare inflammatory breast disease that can be clinically and radiologically mistaken for carcinoma. Although its etiology remains uncertain, potential associations with pregnancy, lactation, hormonal imbalances, autoimmunity, smoking, and various microorganisms have been suggested. This study aimed to evaluate the relationship between IGM and oral health. We included 42 female patients diagnosed with IGM based on histopathological evaluations conducted between September 2018 and October 2023. The reference group consisted of 47 female patients with clinically, radiologically, and laboratory-proven nonspecific mastitis and 36 healthy female individuals. The oral health of all participants was evaluated by an experienced dentist using the "Decayed, Missing and Filled Teeth" (DMFT) index and the "Simplified Oral Hygiene Index" (OHI-S). The ages of IGM patients included in this study ranged from 29 to 51 years, with a mean age of 34.88  $\pm$  4.87 years. The most common clinical findings were pain (n = 38), palpable breast mass, erythema, induration, and dermal sinus. Comparison of the OHI-S and DMFT index values among participants revealed that those diagnosed with IGM had significantly higher values than those in the reference group (P < 0.05). Our findings suggest a potential involvement of poor oral health in the etiology of IGM. Future studies should consider oral health as a factor in IGM etiology and explore the oral microbiota (OMB) in samples obtained from the affected tissue.

Keywords: Idiopathic granulomatous mastitis (IGM); oral health; dental health; Decayed, Missing and Filled Teeth (DMFT) index; Simplified Oral Hygiene Index (OHI-S).

#### Introduction

Idiopathic granulomatous mastitis (IGM) is a rare inflammatory breast disease that can be clinically and radiologically mistaken for carcinoma [1]. It was first described by Kessler and Wolloch in 1972 [2]. Clinically, it most commonly presents with breast pain, skin erythema, palpable mass, nipple retraction, edema, ulceration, and fistula [3]. It frequently shows unilateral involvement and has a recurrence rate of 16%-50%. Since it clinically and radiologically mimics malignant lesions, a histopathological examination is necessary for a differential diagnosis [4]. Although the etiology of IGM remains uncertain, it is suggested that it may be associated with pregnancy, lactation, hormonal imbalances, autoimmunity, smoking, al-antitrypsin deficiency, and various microorganisms [3, 5]. The definitive diagnosis of IGM is achievable by excluding histopathological features of malignant lesions as well as secondary causes that lead to granulomatous inflammation, such as sarcoidosis, granulomatous polyangiitis, tuberculosis, and fungal infection [5]. On histopathological examination, the diagnosis is confirmed through the detection of non-caseating multiple granulomas with an inflammatory reaction disrupting the breast lobules [6].

Poor oral health is recognized as a significant public health problem worldwide. Numerous epidemiological studies have shown that alterations in the oral microbiome not only affect the presence and severity of oral lesions but are also associated with various systemic diseases [7-16]. The oral microbiota (OMB) may induce systemic diseases through various mechanisms. Among the most accepted mechanisms are the spread of oral infection outside the oral cavity, the entry of microbial toxins into the systemic circulation, and systemic inflammation caused by immunological reactions against soluble pathogen antigens [17, 18].

This study aims to evaluate the relationship between IGM and oral health.

# **Materials and methods**

This single-center study was designed as a comparative, crosssectional, prospective study at our tertiary academic medical center. The sample size for this study was determined using G\*Power software (version 3.1.9.7). The power was set at 80%, and the alpha and effect size were maintained at 0.05 and 0.3, respectively. Based on the results of the analysis, the minimum

Associate Editor: Gaetano Isola

DOI: 10.17305/bb.2024.10324

© 2024 Sağlık et al. This article is available under a Creative Commons License (Attribution 4.0 International, as described at https://creativecommons.org/licenses/by/4.0/).

Department of Radiology, Faculty of Medicine, Siirt University, Siirt, Turkey; 2Department of General Surgery, Siirt Training and Research Hospital, Siirt, Turkey; 3Siirt Oral and Dental Health Center, Siirt, Turkey; <sup>4</sup>Department of Internal Medicine, Siirt Training and Research Hospital, Siirt, Turkey.

<sup>\*</sup>Correspondence to Semih Sağlık: drsmhsglk@gmail.com

required sample size was calculated to be 111. However, to account for potential data loss, 125 patients were ultimately included in the study.

Our study involved 42 female patients who underwent ultrasonographic (USG) evaluation between September 2018 and October 2023. They were diagnosed with IGM following clinical, laboratory, radiological, and histopathological evaluations, which included a USG-guided tru-cut breast biopsy for each patient. Hematoxylin and eosin (H&E) staining for histopathological examination, Gram staining for the detection of microorganisms, Ziehl-Neelsen (ZN) staining for the identification of tuberculosis, and Periodic acid-Schiff (PAS) staining for the detection of fungal infections were conducted on all pathological samples. These procedures aimed to rule out secondary causes of granulomatous mastitis. Furthermore, serum angiotensin-converting enzyme (ACE) levels and chest X-rays were analyzed for sarcoidosis, while the cytoplasmic anti-neutrophil cytoplasmic antibodies directed against proteinase 3 (C-ANCA PR-3) levels and the spot urine protein/creatinine ratio were assessed by ELISA and immunofluorescence for granulomatous polyangiitis. Patients with a history of trauma or the presence of a foreign body were excluded from the study. The breast biopsy tissue samples of these patients revealed chronic active inflammation characterized by the presence of inflammatory cells, including polymorphonuclear leukocytes, lymphocytes, and plasma cells, as well as granuloma structures composed of epithelioid histiocytes and multinucleated giant cells. The control group included 47 female patients with clinically, radiologically and laboratory-confirmed nonspecific mastitis, and 36 healthy females. Exclusion criteria encompassed patients with systemic diseases, those who had received periodontal treatment within the last six months, had a history or suspicion of known malignancy, diabetes mellitus, previous tuberculosis or contact history, and those recently vaccinated against tetanus.

Oral examinations were performed by an experienced dentist once informed consent had been obtained from all participants in the study. To evaluate oral health, our study utilized the "Decayed, Missing, and Filled Teeth" (DMFT) and "Simplified Oral Hygiene Index" (OHI-S) indices. The DMFT index quantifies the prevalence of caries by tallying the number of decayed, missing, and filled teeth [19]. The evaluation of each tooth's condition for the DMFT index involved both clinical examination and radiographic assessment, adding together the counts of untreated caries (decayed [D]), missing teeth (missing [M]), and filled teeth (filled [F]). In instances where a tooth exhibited both caries and a filling, it was counted only once.

The OHI-S index is an evaluative tool designed to reflect an individual's oral hygiene status through the assessment of plaque and calculus. This index system involves the examination of three specific regions, namely, the right-posterior region, left-posterior region, and anterior region of both the lower and upper jaws [20]. A total of 12 separate measurements for both plaque and calculus were performed on 6 designated teeth. In our study, buccal surfaces of upper first molars, lingual surfaces of the lower first molars, and labial surfaces of the upper right and lower left incisors were evaluated. The plaque

and calculus indices were calculated separately, and their combined total was used to determine the overall oral hygiene index.

#### **Ethical statement**

This study was conducted in adherence to the principles outlined in the Declaration of Helsinki. Approval was obtained from the Siirt University Non-Invasive Ethics Committee (Decision No: 86081). Written informed consent was obtained from all participants in this study.

### Statistical analysis

The SPSS 20.0 software (Statistical Package for the Social Sciences, Chicago, IL, USA) is used for data analysis. Data pertaining to qualitative variables are presented as number (n) and percentage (%), while quantitative variables are expressed as mean  $\pm$  standard deviation (SD).

In analyzing the study data, the Shapiro–Wilk test was employed to determine whether the continuous variables followed a normal distribution. The Student's t-test was used for comparisons between two independent groups, and one-way analysis of variance (ANOVA) was applied for comparing more than two groups, with the Tukey test conducted for post-hoc intergroup differences. Depending on the sample sizes, either the chi-square test or Fisher's exact test was performed for categorical variables. The Pearson correlation coefficient was used to analyze the relationship between all quantitative variables. A significance level of P < 0.05 was accepted for statistical results.

#### Results

The ages of the IGM patients included in this study ranged between 29–51 years, with a mean age of  $34.88 \pm 4.87$ . The most common clinical findings were pain (n=38), palpable breast mass (n=32), erythema (n=22), induration (n=14), and dermal sinus (n=10) (Figure 1). While bilateral breast involvement was not observed in any patient, 25 patients exhibited right breast involvement and 17 patients had left breast involvement. USG was performed on all patients, and mammography was performed on two patients. All IGM patients underwent USG-guided tru-cut biopsy, which served both for diagnosis and exclusion of malignancy, with the diagnosis subsequently confirmed through histopathology (Figure 2). The clinical and USG findings of the patients are shown in Table 1.

The cases included in this study were categorized into three groups. Group 1 included healthy female subjects with no known systemic or breast diseases. Group 2 comprised female patients who were clinically, radiologically, and laboratory-diagnosed with nonspecific mastitis. Group 3 included female patients with a histopathological diagnosis of IGM. Information regarding the smoking history, menopausal status, history of lactation and hormonal contraceptive use, pregnancy history, body mass index (BMI) values, and external brushing habits of the individuals in all three groups is detailed in Table 2.

Upon comparison of the OHI-S and DMFT index values among the groups, individuals diagnosed with IGM had OHI-S and DMFT index values that were statistically significantly

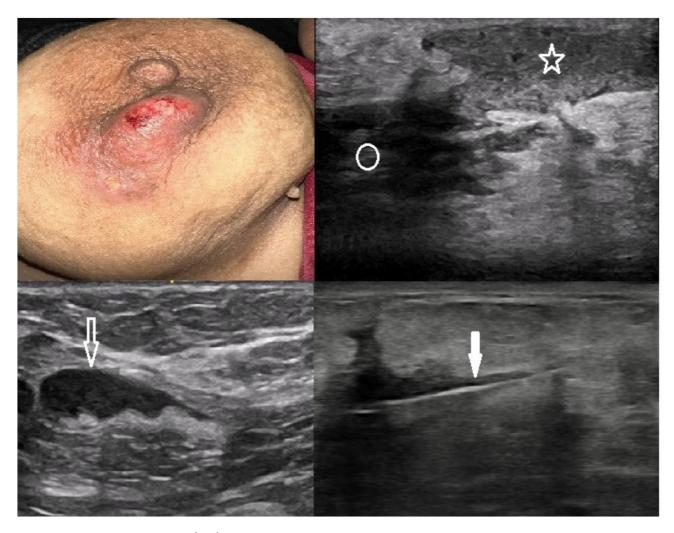

Figure 1. Clinical and ultrasonographic (USG) findings in a 34-year-old woman diagnosed with idiopathic granulomatous mastitis. The patient presented with pain, swelling, and erythema in the areolar region of the left breast. USG examination revealed an irregular hypoechoic lesion (indicated by a circle) within the breast tissue, a collection area (marked with a star) consistent with a superficial abscess beneath the skin, and a lymph node demonstrating asymmetric cortical thickening (denoted by an open arrow) in the axilla. Additionally, the image shows a USG-guided tru-cut biopsy being performed on an irregular hypoechoic lesion (indicated by a closed arrow) in the same patient.

higher than those of individuals in both group 1 and group 2 (P < 0.05). However, no statistically significant difference was observed between group 2 and group 3 concerning both OHI-S and DMFT index values (P = 0.820 and P = 0.980, respectively) (Table 3 and Figure 3).

## **Discussion**

This study was conducted to investigate whether OHI-S and DMFT index values, which are oral health indicators, are associated with IGM. The main finding was that these indices were statistically significantly higher in patients with IGM compared to those in the reference groups. Variables, such as age, BMI, menopausal status, breastfeeding history, pregnancy, use of oral contraceptives (OCS), smoking history, and tooth brushing habits did not show significant differences between the three groups.

While IGM is predominantly observed in younger middle-aged individuals (3rd and 4th decades), literature

reports have indicated its presence across a wider age spectrum, ranging from 11 to 83 years [3]. In our study, the mean age of the IGM cases was 34 years, aligning with the published data. Although IGM is typically present in young women with a history of lactation, there have been rare reports of male patients in the literature [21].

IGM may present clinically with a variety of symptoms and clinical findings, including a painful or painless palpable mass, skin redness, tenderness, sinus formation, ulceration, nipple discharge, and abscess formation [22, 23]. The most commonly reported clinical finding is a palpable painful mass [4, 22]. Consistent with this, the most frequent clinical finding among the IGM patients in our study was a palpable painful breast mass. Fever is generally not an expected symptom [24]. Correspondingly, none of the patients diagnosed with IGM in our study exhibited fever as a symptom or clinical finding. IGM typically presents with unilateral breast involvement, with a predominance for the right breast, while bilateral involvement is rare [1, 4–6]. In line with the literature, all IGM cases in our

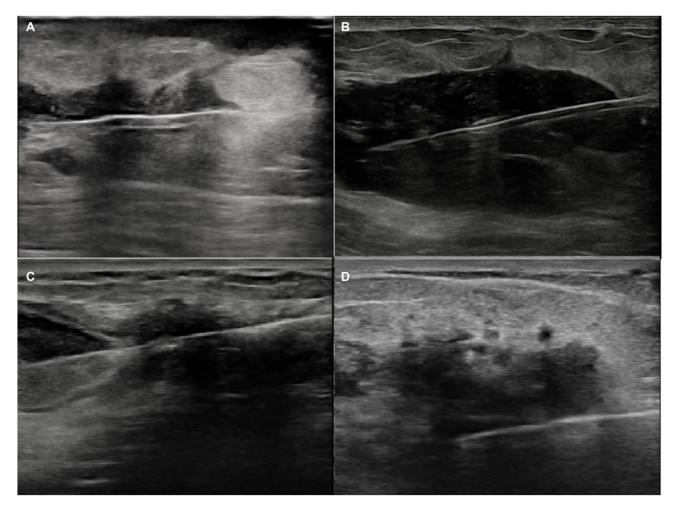

Figure 2. USG-guided tru-cut biopsy images. (A–D) Depicting USG-guided tru-cut biopsies of lesions within the breast parenchyma from four different patients diagnosed with idiopathic granulomatous mastitis. USG: Ultrasonography.

Table 1. Clinical and ultrasonographic findings in patients with idiopathic granulomatous mastitis

	N	%
Clinical findings		
Mass	32	76.2
Pain	38	90.4
Erythema	22	52.4
Induration	14	33.3
Sinus or ulcer	10	23.8
Location		
Right breast	25	59.5
Left breast	17	40.5
Bilateral breast	0	0
Imaging findings		
Ill-defined, irregular, heterogeneous lesions	12	28.5
Multiloculated abscess collections	10	23.8
Well-circumscribed hypoechoic mass	8	19.1
Well-circumscribed hypoechoic mass and	5	11.9
heterogeneous lesions		
Multiloculated abscess collections and	7	16.6
heterogeneous lesions		
Axillary lymphadenopathy	6	14.2

study displayed unilateral involvement with a predominance of the right breast.

Various factors, including autoimmunity, OCS use, infectious agents, hormonal imbalances, pregnancy, hyperprolactinemia, and  $\alpha$ 1-antitrypsin deficiency, have been accused in the etiology of IGM, though none have been conclusively proven [1, 3, 5, 22, 23]. Given that IGM typically affects women of reproductive age with a history of pregnancy and lactation, it has been thought that these factors may be the main underlying cause in the etiology [5, 25, 26]. It is thought that during lactation, the extravasation of secretions may damage the epithelium and trigger a granulomatous inflammatory response [27]. However, the occurrence of IGM in male patients reported in the literature, as well as in a wide age range of 11-83 years and in patients without a history of lactation, suggests that lactation and pregnancy alone cannot be solely responsible for its development [3, 28, 29]. Furthermore, the fact that five patients (11.9%) in our study had no history of lactation and one patient (2.4%) was postmenopausal indicates the influence of other risk factors in the etiology of IGM.

The use of OCS has also been suggested as a contributing factor in the etiology of IGM, postulated to be a risk factor due to its potential to increase breast secretion. Binesh et al. [30] reported

Table 2. Demographic and clinical characteristics among healthy control individuals (group 1), nonspecific mastitis patients (group 2), and idiopathic granulomatous mastitis patients (group 3)

Characteristics	Group 1 $(n = 36)$	Group 2 $(n = 47)$	Group 3 $(n = 42)$	Р
Age, mean (SD), years	$32.83 \pm 6.83$	$32.68 \pm 6.76$	$34.88 \pm 4.87$	0.196
BMI, mean (SD), kg/m <sup>2</sup>	$26.16 \pm 4.61$	$25.4 \pm 4.65$	$25.38 \pm 3.76$	0.669
Brushing teeth, n (%)				0.578
Regular* Irregular**	17 (42.2%) 19 (52.8%)	27 (57.4%) 20 (42.6%)	22 (52.4%) 20 (47.6%)	
Menopausal status, n (%)				0.794
Premenopausal Perimenopausal Postmenopausal	32 (88.9%) 3 (8.4%) 1 (2.7%)	42 (89.4%) 3 (6.4%) 2 (4.2%)	38 (90.4%) 3 (7.1%) 1 (2.5%)	
Smoking, n (%)				0.546
Yes No	4 (11.1%) 32 (88.9%)	5 (10.6%) 42 (89.4%)	5 (11.9%) 37 (88.1%)	
Oral contraceptives, n (%)				0.486
Yes No	10 (27.8%) 26 (72.2%)	11 (23.4%) 36 (76.6%)	12 (28.5%) 30 (71.5%)	
Breast feeding, n (%)				0.656
Yes No	29 (80.5%) 7 (19.5%)	40 (85.1%) 7 (14.9%)	37 (88.1%) 5 (11.9%)	
Gestation, n (%)				0.596
Yes No	32 (88.9%) 4 (11.1%)	44 (93.6%) 3 (6.4%)	40 (95.2%) 2 (4.8%)	

P < 0.05 was considered statistically significant. \*Indicates individuals with the habit of brushing their teeth at least once a day. \*\*Indicates individuals without the habit of brushing their teeth regularly (never or only occasionally). BMI: Body mass index; SD: Standard deviation.

Table 3. OHI-S and DMFT index values among healthy control individuals (group 1), nonspecific mastitis patients (group 2), and idiopathic granulomatous mastitis patients (group 3)

	Group 1 $(n = 36)$	Group 2 (n = 47)	Group 3 (n = 42)	Р
OHI-S, mean $\pm$ SD	$2.5 \pm 1.2$	$2.3 \pm 1.6$	$3.4 \pm 1.6$	<0.05 <sup>a</sup>
Group 1 vs Group 2 Group 1 vs Group 3 Group 2 vs Group 3				0.820 <sup>b</sup> <0.05 <sup>b</sup> <0.05 <sup>b</sup>
DMFT, mean $\pm$ SD	$8.1 \pm 4.4$	$7.8 \pm 4.2$	$11.3 \pm 6.2$	< 0.05 <sup>a</sup>
Group 1 vs Group 2 Group 1 vs Group 3 Group 2 vs Group 3				0.980 <sup>b</sup> < 0.05 <sup>b</sup> < 0.05 <sup>b</sup>

 $^{a}P < 0.05$  was considered statistically significant based on a one-way ANOVA.  $^{b}P < 0.05$  was considered statistically significant based on a one-way ANOVA with a post hoc Tukey test. OHI-S: Simplified Oral Hygiene Index; DMFT: Decayed, Missing and Filled Teeth; SD: Standard deviation; ANOVA: Analysis of variance.

that the frequency of OCS use in IGM was 36%. Aghajanzadeh et al. [31] noted a higher susceptibility to IGM among OCS users. However, Altintoprak et al. [3] reported a variable association between IGM and OCS use, ranging from 0% to 42%, concluding that there is no significant relationship between OCS use and IGM. In our study, the history of OCS use was noted in only 28.5% (12 patients) of the IGM cases, suggesting a diminished role of this factor in the etiology.

Smoking has been another factor implicated in the etiology of the disease. However, due to the widely varying associations reported in the literature, ranging from 0% to 77%, it remains uncertain whether smoking is a definitive etiological factor [32, 33]. Asoglu et al. reported that 77% of patients with IGM had a history of smoking, whereas Baslaim et al. reported no smoking history in their IGM patients [32, 33]. Additionally, Prasad et al. noted that in a study with 73 patients,

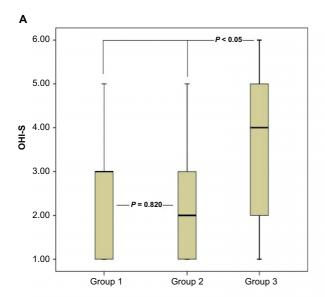

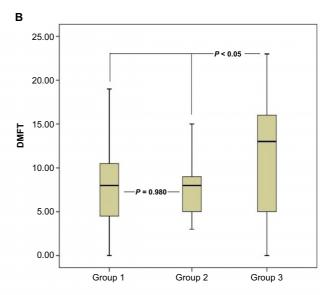

Figure 3. Box plots illustrating the comparative analysis of OHI-S (A) and DMFT (B) index values across groups. The horizontal line within each box depicts the median value, while the lower and upper rows of each box represent the minimum and maximum values, respectively. Group 1 included healthy control individuals. Group 2 comprised female patients who were diagnosed with nonspecific mastitis. Group 3 included female patients with a histopathological diagnosis of IGM. OHI-S: Simplified Oral Hygiene Index; DMFT: Decayed, Missing and Filled Teeth; IGM: Idiopathic granulomatous mastitis.

only two patients (2.74%) were reported to have a history of smoking [34]. In our study, only five patients (11.9%) reported a history of smoking, which challenges the likelihood of smoking being a significant etiological risk factor.

Autoimmunity has emerged as the most widely accepted etiological theory for IGM, largely due to the positive response to steroids and immunosuppressive therapies observed in the treatment of the disease. In addition, immunohistochemical demonstration of T-lymphocyte predominance in biopsy specimens, reported in literature studies, supports this view [29, 35, 36]. It has been reported that an autoimmune response to fat or protein-rich secretion extravasated from breast lobules may cause chronic inflammation [37]. In particular, T cell-mediated inflammation is believed to be responsible for the formation of non-caseating granulomas [35]. However, a definitive etiological trigger for this autoimmune mechanism has yet to be identified [38]. The literature has discussed the co-occurrence of autoimmune diseases, such as erythema nodosum, rheumatoid arthritis (RA), multiple sclerosis (MS), systemic lupus erythematosus (SLE), and psoriasis with IGM, although these cases represent only a small fraction of the total [39-41]. In our study, one patient had psoriasis and two patients had RA, which accounted for only 7.1% of all patients.

Some microbiological agents have been implicated in the etiology of IGM. Histopathological isolation of certain bacterial species, notably *Corynebacterium*, *Streptococci*, and *Propionibacterium*, has been reported. The most frequently isolated species is *Corynebacterium* species [42–45]. In a study conducted by Taylor et al. on 62 patients, *Corynebacterium* species were isolated in 55% of the cases, with fever and fistula formation being more frequently observed in these cases [46]. However, since *Corynebacterium* species are members of the normal skin flora,

it is challenging to determine whether they are causative of infection or merely contaminants [47]. Furthermore, the literature suggests that molecular-based analyses have not detected microbiological agent positivity among many flora bacteria, including common infectious agents, and no growth has been observed in culture samples [3, 48]. The assumption of a bacterial role in the etiology of IGM is further weakened by the observation that IGM patients typically do not benefit from antibiotic treatments and do not experience clinical improvement. In our study, we did not identify any bacteriological agents in culture samples obtained from IGM patients.

Due to the lack of characteristic imaging features in IGM, diagnosis through radiological methods is challenging [49]. USG is often the imaging modality of choice, given the typically young age of the patient population [50]. USG may reveal hypoechoic, heterogeneous lesions with a tubular configuration, hypoechoic masses with lobulated contours, multiloculated abscess formations, fistulas extending to the skin, or axillary lymphadenopathy [29]. Doppler USG examination usually shows increased vascularity in the affected breast parenchyma [51]. Mammography is recommended to exclude microcalcifications in cases of suspected malignancy but usually does not provide specific information. Microcalcifications are generally not an expected imaging finding in patients with IGM [50, 52]. In our study, the most frequent USG findings were hypoechoic, heterogeneous, tubular lesions observed in 28.5% (12 patients) of the patients, multiloculated abscess collections in 23.8% (10 patients) of the patients, and well-circumscribed hypoechoic mass lesions in 19% (8 patients) of the patients. Axillary lymphadenopathy was detected in 14.2% (6 patients) of the patients.

Since reliance on imaging findings for diagnosis can lead to misdiagnosis and inappropriate treatment, histopathological examination is essential for a definitive diagnosis of IGM. Fine needle aspiration biopsy (FNAB) has a low sensitivity and is considered to have a limited role in IGM diagnosis [53]. There are documented instances in the literature where patients were misdiagnosed with carcinoma based on FNAB results and consequently received incorrect treatment [54–56]. As a result, a more conclusive diagnosis requires a tru-cut biopsy or comprehensive breast tissue sampling [57]. In our study, the diagnosis of all IGM patients was established through tru-cut biopsy, with subsequent follow-up and treatment tailored to this confirmation.

The oral cavity provides an ideal environment for microorganisms, owing to its suitable temperature, humidity, and nutrient abundance [58]. A dynamic interaction exists between these microorganisms and the host organism, and any disturbance in this balance can lead to a microbial imbalance known as dysbiosis [59, 60]. In cases of dysbiosis, some microbial colonies become more widespread and may cause pathogenic effects on the host organism [60]. Dysbiotic changes have been linked to local diseases, such as dental caries and periodontal disease, and may be implicated in the etiology of various systemic diseases, including cardiovascular disease, pneumonia, malignancies, diabetes, obesity, autoimmune diseases, cystic fibrosis, and cerebral or hepatic abscesses [8–16].

Poor oral hygiene facilitates the colonization of pathogenic microorganisms in periodontal tissues. Given the anatomical proximity of periodontal tissues to the bloodstream, endotoxins and/or cytokines released by these pathogenic microorganisms can directly or indirectly enter the systemic circulation, leading to bacteremia and inflammation in distant organs [17, 61, 62]. Research has demonstrated that systemic concentrations of certain pro-inflammatory cytokines are elevated in instances of periodontal inflammation, with serum levels of these biomarkers significantly decreasing following treatment [61, 63, 64]. Consequently, poor oral health affects not only the periodontal inflammatory processes but also the systemic inflammatory status.

Periodontal inflammation or chronic bacteremia predisposes to the development of a systemic immune reaction. In recent studies, Porphyromonas gingivalis and Treponema denticola have been found to trigger a systemic immune response [65, 66]. It has been demonstrated that some periodontal pathogens can exacerbate various microvascular complications, such as nephropathy, retinopathy, and neuropathy in diabetes patients, and increase cardiorenal mortality twofold [62, 67]. Some periodontal pathogens, especially Fusobacterium nucleatum, have been shown to cause adverse pregnancy outcomes, such as low birth weight or stillbirth [68, 69]. Cestari et al. [70] have reported a predisposition to Alzheimer's disease in the context of periodontal inflammation, with an increase in proinflammatory cytokines observed in affected patients. Zhang et al. [71] suggested that some periodontal pathogens could initiate a systemic inflammatory response through the hematogenous pathway in mouse models, subsequently leading to systemic osteoporosis. Bernhard et al. [72] suggested that the inflammation caused by abundant periodontal pathogens in subgingival biofilm

samples from breast cancer cases might indirectly contribute to the development of the disease. Sfreddo et al. [73] reported that women diagnosed with periodontitis had a two to three times higher risk of developing breast cancer compared to healthy controls. da Silva et al. [12] suggested that a strain variant of *Streptococcus constellatus*, emerging through genetic recombination within the periodontal pocket, may have the potential to form brain abscesses. Additionally, numerous studies have shown that periodontal inflammation plays an active role in triggering or exacerbating autoimmune diseases, including SLE, primary sclerosing cholangitis, RA, Sjögren's syndrome, and autoimmune hepatitis [74–77].

To the best of our knowledge, this is the first study to examine the relationship between poor oral health and IGM. In this study, we observed that the OHI-S index values, which indicate deficiencies in oral hygiene, and DMFT index values, which reflect poor oral health, were significantly higher in patients with a histopathological diagnosis of IGM compared to those without such a diagnosis. This finding led us to draw a connection between IGM and poor oral health. Given the observed effectiveness of steroid or immunosuppressive treatments in patients with IGM, we hypothesize that the mechanism underlying this association may be initiated or exacerbated by a distant organ inflammation. This inflammation could result from endotoxins or cytokines from the OMB entering the circulatory system due to dysbiotic changes.

#### Conclusion

In conclusion, our findings suggest that poor oral health may be involved in the etiology of IGM. Therefore, it would be beneficial for future research to incorporate oral health considerations into the etiological study of IGM and to investigate the OMB in samples taken from the target tissue. Furthermore, should our findings be confirmed by subsequent studies involving a larger number of patients, precautions regarding poor oral health could contribute to decreasing the incidence of IGM.

# Acknowledgments

We extend our sincere gratitude to all parties who generously contributed to this study.

**Conflicts of interest:** Authors declare no conflicts of interest.

Funding: Authors received no specific funding for this work.

**Data availability:** Data related to this study can be obtained from the corresponding author upon reasonable request.

Submitted: 30 January 2024 Accepted: 11 March 2024 Published online: 14 March 2024

# References

[1] Martinez-Ramos D, Simon-Monterde L, Suelves-Piqueres C, Queralt-Martin R, Granel-Villach L, Laguna-Sastre JM, et al. Idiopathic granulomatous mastitis: a systematic review of 3060 patients. Breast J 2019;25(6):1245–50. https://doi.org/10.1111/tbj.13446.

- [2] Kessler E, Wolloch Y. Granulomatous mastitis: a lesion clinically simulating carcinoma. Am J Clin Pathol 1972;58:642-6. https://doi.org/10.1093/ajcp/58.6.642.
- [3] Altintoprak F, Kivilcim T, Ozkan OV. Aetiology of idiopathic granulomatous mastitis. World J Clin Cases 2014;2(12):852. https://doi.org/10.12998/wjcc.v2.i12.852.
- [4] Grover H, Grover SB, Goyal P, Hegde R, Gupta S, Malhotr, et al. Clinical and imaging features of idiopathic granulomatous mastitis-The diagnostic challenges and a brief review. Clin Imag 2021;69:126–32. https:// doi.org/10.1016/j.clinimag.2020.06.022.
- [5] Yin Y, Liu X, Meng Q, Han X, Zhang H, Lv Y. Idiopathic granulomatous mastitis: etiology, clinical manifestation, diagnosis and treatment. J Investig Surg 2022;35(3):709-20. https://doi.org/10.1080/08941939. 2021.1894516.
- [6] Azzam MI, Alnaimat F, Al-Nazer MW, Awad H, Odeh G, Al-Najar M, et al. Idiopathic granulomatous mastitis: clinical, histopathological, and radiological characteristics and management approaches. Rheumatol Int 2023;18:1-11. https://doi.org/10.1007/s00296-023-05375.6
- [7] Seymour GJ. Good oral health is essential for good general health: the oral-systemic connection. CMI 2007;13:1-2. https://doi.org/10.1111/j. 1469-0691.2007.01797.x.
- [8] Wade WG. The oral microbiome in health and disease. Pharmacol Res 2013;69(1):37-143. https://doi.org/10.1016/j.phrs.2012.11.006.
- [9] Zorba M, Melidou A, Patsatsi A, Ioannou E, Kolokotronis A. The possible role of oral microbiome in autoimmunity. Int J Women's Dermatol 2020;6(5):357-64. https://doi.org/10.1016/j.ijwd.2020.07.011.
- [10] Farrell JJ, Zhang L, Zhou H, Chia D, Elashoff D, Akin D. Variations of oral microbiota are associated with pancreatic diseases including pancreatic cancer. Gut 2012;61(4):582-8. https://doi.org/10.1136/gutjnl-2011-300784.
- [11] Koren O, Spor A, Felin J, Fåk F, Stombaugh J, Tremaroli V. Human oral, gut, and plaque microbiota in patients with atherosclerosis. PNAS 2011;108(Supp\_1):4592-98. https://doi.org/10.1073/pnas.1011383107.
- [12] da Silva RM, Caugant DA, Josefsen R, Tronstad L, Olsen I. Characterization of Streptococcus constellatus strains recovered from a brain abscess and periodontal pockets in an immunocompromised patient. J Periodontol 2004;75(12):1720-23. https://doi.org/10.1902/jop.2004.75.12.1720.
- [13] Schiff E, Pick N, Oliven A, Odeh M. Multiple liver abscesses after dental treatment. J Clin Gastroenterol 2003;36(4):369–71. https://doi.org/10.1097/00004836-200304000-00020.
- [14] Rogers GB, Carroll MP, Serisier DJ, Hockey PM, Jones G, Kehagia V. Use of 16S rRNA gene profiling by terminal restriction fragment length polymorphism analysis to compare bacterial communities in sputum and mouthwash samples from patients with cystic fibrosis. J Clin Microbiol 2006;44(7):2601-4. https://doi.org/10.1128/ICM.02282-05.
- [15] Mitchell-Lewis D, Engebretson SP, Chen J, Lamster IB, Papapanou PN. Periodontal infections and pre-term birth: early findings from a cohort of young minority women in New York. Eur J Oral Sci 2001;109(1):34–9. https://doi.org/10.1034/j.1600-0722.2001.00966.x.
- [16] Goodson JM, Groppo D, Halem S, Carpino E. Is obesity an oral bacterial disease? J Dent Res 2009;88(6):519-23. https://doi.org/10.1177/0022034509338353.
- [17] Lee YH, Chung SW, Auh QS, Hong SJ, Lee YA, Jung J. Progress in oral microbiome related to oral and systemic diseases: an update. Diagnostics 2021;11(7):1283. https://doi.org/10.3390/diagnostics11071283.
- [18] Maddi A, Scannapieco FA. Oral biofilms, oral and periodontal infections, and systemic disease. Am J Dent 2013;26(5):249-54.
- [19] Bischoff JI, Van der Merwe EHM, Retief DH, Barbakow FH, Cleaton-Jones PE. Relationship between fluoride concentration in enamel, DMFT index, and degree of fluorosis in a community residing in an area with a high level of fluoride. J Dent Res 1976;55(1):37-42. https://doi. org/10.1177/00220345760550012001.
- [20] Greene JG, Vermillion JR. The simplified oral hygiene index. J Am Dent Assoc 1964;68(1):7-13. https://doi.org/10.14219/jada.archive. 1964.0034.
- [21] Khanna R, Prasanna GV, Gupta P, Kumar M, Khanna S, Khanna AK. Mammary tuberculosis: report on 52 cases. Postgrad Med J 2002;78(921):422-4. https://doi.org/10.1136/pmj.78.921.422.
- [22] Barreto DS, Sedgwick EL, Nagi CS, Benveniste AP. Granulomatous mastitis: etiology, imaging, pathology, treatment, and clinical findings. Breast Cancer Res Treat 2018;171:527–34. https://doi.org/10.1007/ s10549-018-4870-3.

- [23] Esmaeil NK, Salih AM, Hammood ZD, Pshtiwan LR, Abdullah AM, Kakamad FH, et al. Clinical, microbiological, immunological and hormonal profiles of patients with granulomatous mastitis. Biomed Rep 2023;18(6):1-8. https://doi.org/10.3892/br.2023.1624.
- [24] Tuli R, O'Hara BJ, Hines J, Rosenberg AL. Idiopathic granulomatous mastitis masquerading as carcinoma of the breast: a case report and review of the literature. Int Semin Surg Oncol 2007;4(1):1-4. https://doi.org/10.1186/1477-7800-4-21.
- [25] Azizi A, Prasath V, Canner J, Gharib M, Sadat Fattahi A, Naser Forghani M, et al. Idiopathic granulomatous mastitis: Management and predictors of recurrence in 474 patients. Breast J 2020;26(7):1358-62. https://doi.org/10.1111/tbj.13822.
- [26] Pak H, Maghsoudi LH, Soltanian A, Jafarinia S. Evaluation of clinical manifestation and risk factors of idiopathic granulomatous mastitis. Int J Surg Open 2021;35:100380. https://doi.org/10.1016/j.ijso.2021. 100380.
- [27] Erhan Y, Veral A, Kara E, Özdemir N, Kapkac M, Özdedeli E. A clinicopthologic study of a rare clinical entity mimicking breast carcinoma: idiopathic granulomatous mastitis. Breast 2000;9(1):52-6. https://doi.org/10.1054/brst.1999.0072.
- [28] Bakaris S, Yuksel M, Cıragil P, Guven MA, Ezberci F, Bulbuloglu E. Granulomatous mastitis including breast tuberculosis and idiopathic lobular granulomatous mastitis. Can J Surg 2006;49(6):427-30.
- [29] Gautier N, Lalonde L, Tran-Thanh D, El Khoury M, David J, Labelle M. Chronic granulomatous mastitis: imaging, pathology and management. Eur J Radiol 2013;82(4):e165-75. https://doi.org/10.1016/j.ejrad. 2012.11.010
- [30] Binesh F, Kargar S, Zahir ST, Behniafard N, Navabi H, Arefanian S. Idiopathic granulomatous mastitis, a clinicopathological review of 22 cases. J Clin Exp Pathol 2014;4(2):157. https://doi.org/10.4172/2161-0681.1000157.
- [31] Aghajanzadeh M, Hassanzadeh R, Sefat SA, Alavi A, Hemmati H, Delshad MSE, et al. Granulomatous mastitis: presentations, diagnosis, treatment and outcome in 206 patients from the north of Iran. Breast 2015;24(4):456-60. https://doi.org/10.1016/j.breast.2015.04.003.
- [32] Asoglu O, Ozmen V, Karanlik H, Tunaci M, Cabioglu N, Igci A. Feasibility of surgical management in patients with granulomatous mastitis. Breast J 2005;11(2):108-14. https://doi.org/10.1111/j.1075-122X.2005. 21576.x.
- [33] Baslaim MM, Khayat HA, Al-Amoudi SA. Idiopathic granulomatous mastitis: a heterogeneous disease with variable clinical presentation. World J Surg 2007;31:1677-81. https://doi.org/10.1007/s00268-007-9116-1.
- [34] Prasad S, Jaiprakash P, Dave A, Pai D. Idiopathic granulomatous mastitis: an institutional experience. Turk J Surg 2017;33(2):100. https://doi.org/10.5152/turkjsurg.2017.3439.
- [35] Cserni G, Szajki K. Granulomatous lobular mastitis following drug-induced galactorrhea and blunt trauma. Breast J 1999;5(6):398– 403. https://doi.org/10.1046/j.1524-4741.1999.97040.x.
- [36] Pereira FA, Mudgil AV, Macias ES, Karsif K. Idiopathic granulomatous lobular mastitis. Int J Dermatol 2012;51(2):142-51. https://doi.org/10. 1111/j.1365-4632.2011.05168.x.
- [37] Diesing D, Axt-Fliedner R, Hornung D, Weiss JM, Diedrich K, Friedrich, et al. Granulomatous mastitis. Arch Gynecol Obstet 2004;269:233-6. https://doi.org/10.1007/s00404-003-0561-2.
- [38] Carolina M, Vincenzo DP, Angela M, Giuseppe D, Salvatore B, Gabriele S. Diagnostic techniques and multidisciplinary approach in idiopathic granulomatous mastitis: a revision of the literature. Acta Biomed Ateneo Parmense 2019;90(1):11. https://doi.org/10.23750 %2Fabm.v90i1.6607.
- [39] Deng JQ, Yu L, Yang Y, Feng XJ, Sun J, Liu J, et al. Steroids administered after vacuum-assisted biopsy in the management of idiopathic granulomatous mastitis. J Clin Pathol 2017;70(10):827-31. https://doi.org/10. 1136/jclinpath-2016-204287.
- [40] Mahmodlou R, Dadkhah N, Abbasi F, Nasiri J, Valizadeh R. Idiopathic granulomatous mastitis: dilemmas in diagnosis and treatment. Electron Phys 2017;9(9):5375. https://doi.org/10.19082/5375.
- [41] Chandanwale S, Naragude P, Shetty A, Sawadkar M, Raj A, Bhide A, et al. Cytomorphological spectrum of granulomatous mastitis: a study of 33 cases. Eur J Breast Health 2020;16(2):146. https://doi.org/10.5152/ejbh.2020.5185.
- [42] Yu HJ, Deng H, Ma J, Huang SJ, Yang JM, Huang YF, et al. Clinical metagenomic analysis of bacterial communities in breast abscesses of granulomatous mastitis. Int J Infect Dis 2016;53:30–3. https://doi.org/ 10.1016/j.ijid.2016.10.015.

- [43] Tauch A, Fernandez-Natal I, Soriano F. A microbiological and clinical review on Corynebacterium kroppenstedtii. Int J Infect Dis 2016;48: 33-9. https://doi.org/10.1016/j.ijid.2016.04.023.
- [44] D'Alfonso TM, Moo TA, Arleo EK, Cheng E, Antonio LB, Hoda SA. Cystic neutrophilic granulomatous mastitis: further characterization of a distinctive histopathologic entity not always demonstrably attributable to corynebacterium infection. Am J Surg Pathol 2015;39:1440-7. https:// doi.org/10.1097/PAS.000000000000479.
- [45] Renshav AA, Derhagopian RP, Gould EW. Cystic neutrophilic granulomatous mastitis: an underappreciated pattern strongly associated with gram-positive Bacilli. Am J Clin Pathol 2011;136:424–7. https://doi.org/ 10.1309/AJCP1W9JBRYOQSNZ.
- [46] Taylor GB, Paviour SD, Musaad S, Jones WO, Holland DJ, A clinicopathological review of 34 cases of inflammatory breast disease showing an association between corynebacteria infection and granulomatous mastitis. Pathology 2003;35:109–19. https://doi.org/10.1080/0031302031000082197.
- [47] Paviour S, Musaad S, Roberts S, Taylor G, Taylor S, Shore K, et al. Corynebacterium species isolated from patients with mastitis. Clin Infect Dis 2002;35:1434-40. https://doi.org/10.1086/344463.
- [48] Kıvılcım T, Altıntoprak F, Memiş B, Ferhatoğlu MF, Kartal A, Dikicier E, et al. Role of bacteriological agents in idiopathic granulomatous mastitis: real or not? Eur J Breast Health 2019;15(1):32.
- [49] Zhou F, Liu L, Liu L, Yu L, Wang F, Xiang Y, et al. Comparison of conservative versus surgical treatment protocols in treating idiopathic granulomatous mastitis: a meta-analysis. Breast Care 2020;15(4):415– 20. https://doi.org/10.1159/000503602.
- [50] Vanovcanova L, Lehotska V, Machalekova K, Waczulikova I, Minarikova E, Rauova K, et al. Idiopathic Granulomatous Mastitis a new approach in diagnostics and treatment. Neoplasma 2019;66(4):661-8. https://doi.org/10.4149/neo\_2019\_190201N100.
- [51] Yildiz S, Aralasmak A, Kadioglu H, Toprak H, Yetis H, Gucin Z, et al. Radiologic findings of idiopathic granulomatous mastitis. Med Ultrason 2015;17(1):39–44. https://doi.org/10.11152/mu.2013.2066.171.rfm.
- [52] Kataria N, Parker EU, Kilgore MR, Scheel JR. Idiopathic granulomatous mastitis of the breast: radiologic-pathologic correlation. JBI 2021;3(1):87-92. https://doi.org/10.1093/jbi/wbaa107.
- [53] Larsen LJH, Peyvandi B, Klipfel N, Grant E, Iyengar G. Granulomatous lobular mastitis: imaging, diagnosis, and treatment. AJR Am J Roentgenol 2009;193(2):574-581. https://doi.org/10.2214/AJR.08.1528.
- [54] Kuba S, Yamaguchi J, Ohtani H, Shimokawa I, Maeda S, Kanematsu T. Vacuum-assisted biopsy and steroid therapy for granulomatous lobular mastitis: report of three cases. Surg Today 2009;39:695–9. https://doi.org/10.1007/s00595-008-3891-7.
- [55] Bani-Hani KE, Yaghan RJ, Matalka II, Shatnawi NJ. Idiopathic granulomatous mastitis: time to avoid unnecessary mastectomies. Breast J 2004;10(4):318-22. https://doi.org/10.1111/j.1075-122X.2004.21336.x.
- [56] Lee JH, Oh KK, Kim EK, Kwack KS, Jung WH, Lee HK. Radiologic and clinical features of idiopathic granulomatous lobular mastitis mimicking advanced breast cancer. YMJ 2006;47(1):78-84. https://doi.org/10. 3349/ymj.2006.47.1.78.
- [57] Pala EE, Ekmekci S, Kılıc M, Dursun A, Colakoglu G, Karaali C, et al. Granulomatous mastitis: a clinical and diagnostic dilemma. Turkish J Pathol 2022;38(1):40. https://doi.org/10.5146%2Ftjpath.2021.01554.
- [58] Dewhirst FE, Chen T, Izard J, Paster BJ, Tanner AC, Yu WH, et al. The human oral microbiome. J Bacteriol 2010;192(19):5002-17. https://doi. org/10.1128/JB.00542-10.
- [59] Goodacre R. Metabolomics of a superorganism. J Nutr 2007;137(1):259S-66S. https://doi.org/10.1093/jn/137.1.259S.
- [60] Tamboli CP, Neut C, Desreumaux P, Colombel JF. Dysbiosis in inflammatory bowel disease, Gut 2004;53(1):1. https://doi.org/10.1136/gut.53.1.1.

- [61] Peng X, Cheng L, You Y, Tang C, Ren B, Li Y, et al. Oral microbiota in human systematic diseases. Int J Oral Sci 2022;14(1):14. https://doi.org/ 10.1038/s41368-022-00163-7.
- [62] Issrani R, Reddy J, Dabah THEM, Prabhu N, Alruwaili MK, Munisekhar MS, et al. Exploring the mechanisms and association between oral microflora and systemic diseases. Diagnostics 2022;12(11):2800. https://doi.org/10.3390/diagnostics12112800.
- [63] Torrungruang K, Katudat D, Mahanonda R, Sritara P, Udomsak A. Periodontitis is associated with elevated serum levels of cardiac biomarkers-Soluble ST2 and C-reactive protein. J Clin Periodontol 2019;46:809-818. https://doi.org/10.1111/jcpe.13149.
- [64] Esparbès P, Legrand A, Bandiaky ON, Chéraud-Carpentier M, Martin H, Montassier E, et al. Subgingival microbiota and cytokines profile changes in patients with periodontitis: a pilot study comparing healthy and diseased sites in the same oral cavities. Microorganisms 2021;9(11):2364. https://doi.org/10.3390/microorganisms9112364.
- [65] Chukkapalli SS, Rivera MF, Velsko IM, Lee JY, Chen H, Zheng D, et al. Invasion of oral and aortic tissues by oral spirochete Treponema denticola in ApoE-/- mice causally links periodontal disease and atherosclerosis. Infect Immun 2014;82(5):1959-67. https://doi.org/10.1128/IAI. 01511-14.
- [66] Velsko IM, Chukkapalli SS, Rivera MF, Lee JY, Chen H, Zheng D, et al. Active invasion of oral and aortic tissues by Porphyromonas gingivalis in mice causally links periodontitis and atherosclerosis. PloS One 2014;9(5):e97811. https://doi.org/10.1371/journal.pone.0097811.
- [67] Bui FQ, Almeida-da-Silva CLC, Huynh B, Trinh A, Liu J, Woodward J, et al. Association between periodontal pathogens and systemic disease. Biomedical journal, 2019;42(1):27-35. https://doi.org/10.1016/j.bi.2018.12.001.
- [68] Han YW, Wang X. Mobile microbiome: oral bacteria in extra-oral infections and inflammation. J Dent Res 2013;92(6):485-91. https://doi. org/10.1177/0022034513487559.
- [69] Han YW. Fusobacterium nucleatum: a commensal-turned pathogen. Curr Opin Microbiol 2015;23:141-7. https://doi.org/10.1016/j.mib.2014. 11.013.
- [70] Cestari JA, Fabri GM, Kalil J, Nitrini R, Jacob-Filho W, de Siqueira JT, et al. Oral infections and cytokine levels in patients with Alzheimer's disease and mild cognitive impairment compared with controls. J. Alzheimers Dis 2016;52:1479-85. https://doi.org/10.3233/JAD-160212.
- [71] Zhang ZY, Xie MR, Liu Y, Li YX, Wu K, Ding YM. Effect of periodontal pathogens on total bone volume fraction: a phenotypic study. Curr Med Sci 2020;40:753-60. https://doi.org/10.1007/s11596-020-2243-8.
- [72] Bernhard VR, Faveri M, Santos MS, Gomes MDCM, Batitucci RG, Tanaka CJ, et al. Subgingival microbial profile of women with breast cancer: a cross-sectional study. Cancer Res 2019;39:1-7. https://doi. org/10.1186/s41241-019-0082-3.
- [73] Sfreddo CS, Maier J, De David SC, Susin C, Moreira CHC. Periodontitis and breast cancer: a case-control study. Community Dent Oral Epidemiol 2017;45(6):545–51. https://doi.org/10.1111/cdoe.12318.
- [74] Huang X, Huang Y, Zheng J, Lu Y, Mai Z, et al. The oral microbiome in autoimmune diseases: friend or foe? J Transl Med 2023;21(1):1-24. https://doi.org/10.1186/s12967-023-03995-x.
- [75] Liu C, Chu D, Kalantar-Zadeh K, George J, Young HA, Liu G. Cytokines: from clinical significance to quantification. Adv Sci 2021;8(15):2004433. https://doi.org/10.1002/advs.202004433.
- [76] Gao L, Cheng Z, Zhu F, Bi C, Shi Q, Chen X. The oral microbiome and its role in systemic autoimmune diseases: a systematic review of big data analysis. Front Big Data 2022;5:927520. https://doi.org/10.3389/fdata. 2022.927520.
- [77] Nikitakis NG, Papaioannou W, Sakkas LI, Kousvelari E. The autoimmunity-oral microbiome connection. Oral Dis 2017;23(7):828-39. https://doi.org/10.1111/odi.12589.

# Related articles published in BJBMS

- 1. Clinical applications of avian eggshell-derived hydroxyapatite
  - Horia Opris et al., BJBMS, 2020
- 2. Comparison of the vitality tests used in the dental clinical practice and histological analysis of the dental pulp

Ana Tenyi et al., BJBMS, 2022