

RESEARCH ARTICLE

Endometrial mesonephric-like adenocarcinoma: Clinicopathologic features, treatment, and outcomes

Shuping Yan  ^{1#}, Yanpeng Tian  ^{2#}, Mingyue Li  ^{2#}, Xiaonan Wang², Jiayi Wang  ², Kuisheng Chen  ¹, Tianjiao Lai  ², Ye Zhang  ², Xiaoxiao Zhang  ², Yana Liu  ², Yuxi Jin  ², Xueyan Liu  ², Meng Mao  ², Qian Wang², and Ruixia Guo  ^{2*}

Endometrial mesonephric-like adenocarcinoma (MLA) is a rare subtype of uterine corpus endometrial carcinoma (UCEC) first described in 2016. The clinicopathological features, treatment options, and prognosis of endometrial MLA remain poorly understood. In this study, we retrospectively analyzed the clinicopathological characteristics, molecular features, treatment regimens, and outcomes of 11 patients diagnosed with endometrial MLA. The most prevalent symptom observed was postmenopausal bleeding. Notably, 78% (7 out of 9) of patients were diagnosed at advanced FIGO stages (II–IV), with four cases presenting with distant metastasis upon initial examination. Multivisceral metastases were identified in three cases, with lung metastases being the most common, occurring in 45% of patients. The median progression-free survival (PFS) was 16 months (95% confidence intervals: 6–26). All tumors tested negative for progesterone receptors (PR), while 91% of patients (10 out of 11) were negative for estrogen receptors (ER). Most patients exhibited positive immunohistochemical staining for “mesonephric-like” markers, including GATA-binding protein 3 (GATA-3), thyroid transcription factor-1 (TTF-1), and CD10. Furthermore, 91% of patients showed a wild-type p53 immunostaining pattern. Among the 11 patients, five underwent *KRAS* mutation testing, revealing *KRAS* mutations in all tested individuals (p.G12D in 2/5, p.G12A in 1/5, p.G12V in 1/5, and p.G13D in 1/5). These findings indicate that 78% of endometrial MLA patients were diagnosed at an advanced stage and suggest that this subtype may exhibit more aggressive behavior compared to endometrial endometrioid carcinoma. The consistent presence of *KRAS* mutations in patients who underwent testing highlights the potential role of *KRAS* in the initiation and progression of endometrial MLA, positioning it as a promising therapeutic target.

Keywords: Uterine cancer, mesonephric-like adenocarcinoma, clinicopathological features, prognosis, retrospective analysis, *KRAS* mutation.

Introduction

Uterine cancer ranks among the most prevalent gynecological malignancies worldwide, with its incidence rising each year [1, 2]. According to cancer statistics for 2023, uterine corpus cancer is the fourth most common malignancy among women in the United States, with nearly 66,200 new cases diagnosed and approximately 13,030 deaths in the United States [1]. In China, uterine cancer is the eighth most frequently diagnosed malignancy in women [3]. Approximately 90% of uterine cancers are classified as endometrial carcinomas (ECs) [4]. Recent trends indicate a rising incidence of ECs, often with an earlier onset age. Several risk factors have been identified for ECs, including obesity, nulliparity, elevated insulin levels, and the use of tamoxifen [5]. The predominant subtypes of ECs are endometrioid and serous carcinomas, which account for 80%–85% and 5%–10% of newly diagnosed cases, respectively [6]. A recent study identified novel and rare histopathological subtypes. McFarland et al. [7] reported in 2016 on seven cases of uterine cancers and five

cases of ovarian cancers diagnosed as mesonephric-like adenocarcinoma (MLA). Subsequently, there has been an increase in reported cases of endometrial MLA, which correlates with a poor prognosis. Given that the pathogenesis of MLA is not yet fully understood, it is imperative to allocate resources to explore the clinical, pathological, and molecular features of MLA to enhance therapeutic guidance and improve prognostic outcomes.

In 2020, the World Health Organization (WHO) classified MLA as a novel pathological category of female genital tumors [8]. Currently, MLA is recognized as an exceedingly rare and diagnostically challenging subtype of ECs. Previous studies indicate that endometrial MLA comprises approximately 1% of EC cases [9]. Despite its low incidence, MLA has garnered international attention as a distinct entity within the spectrum of endometrial malignancies, predominantly affecting postmenopausal women. Clinically, endometrial MLA often presents with abnormal uterine bleeding, pelvic pain, or is discovered incidentally during imaging studies [10]. Endometrial

¹Department of Pathology, The First Affiliated Hospital of Zhengzhou University, Zhengzhou, Henan, China; ²Department of Obstetrics and Gynecology, The First Affiliated Hospital of Zhengzhou University, Zhengzhou, Henan, China.

*Correspondence to Ruixia Guo: grxcdxzuz@163.com

[#]Shuping Yan, Yanpeng Tian and Mingyue Li contributed equally to this work.

DOI: 10.17305/bb.2025.12993

© 2025 Yan et al. This article is available under a Creative Commons License (Attribution 4.0 International, as described at <https://creativecommons.org/licenses/by/4.0/>).

MLA exhibits malignant characteristics, aggressive growth patterns, and a poor prognosis [7]. Pors et al. [10, 11] identified that patients with advanced-stage endometrial MLA had a worse prognosis, characterized by shorter progression-free survival (PFS) and overall survival (OS). Platinum- and taxane-based chemotherapy remains the standard first-line treatment for ECs [12]. However, advancements in targeted therapy and immunotherapy have improved outcomes for advanced and recurrent ECs [13, 14]. Currently, surgery is the preferred treatment for early-stage endometrial MLA. Nonetheless, due to the rarity of endometrial MLA, standardized and effective therapeutic options for advanced stages and recurrences remain lacking. Consequently, the prognosis for advanced-stage endometrial MLA is still unfavorable.

Accurate diagnosis of MLA necessitates a comprehensive approach involving clinical, radiological, and histopathological evaluations, including immunohistochemical analysis to distinguish it from other endometrial malignancies. Histologically, endometrial MLA presents various architectural patterns and cytological features, including tubular, solid, ductal, papillary, retiform, and sex cord-like structures [15]. Immunohistochemical profiling of MLA-associated markers typically reveals positivity for GATA binding protein 3 (GATA3), transcription termination factor 1 (TTF1), calretinin, and CD10 [10]. Notably, estrogen receptor (ER) and progesterone receptor (PR) are often negative. Molecular analyses have identified mutations in KRAS, NRAS, PIK3CA, and ARID1A in MLA tissues [10, 16]. However, the clinicopathological features and pathogenesis of MLA remain poorly understood. Given the limited information available, further elucidation of MLA's clinical behavior, optimal management strategies, and prognostic factors is necessary.

This study retrospectively investigates the clinicopathological features and prognosis of 11 patients diagnosed with endometrial MLA. By enhancing our understanding of the clinical characteristics, histopathological features, and treatment outcomes associated with MLA, we aim to improve diagnostic accuracy, tailor treatment interventions, and refine prognostic predictions for patients afflicted with endometrial MLA. Ultimately, this research seeks to provide valuable insights that may inform future investigations and clinical decision-making for patients with MLA.

Materials and methods

Study design

This study is a single-center retrospective analysis conducted by the Department of Obstetrics and Gynecology at the First Affiliated Hospital of Zhengzhou University. We enrolled 11 patients diagnosed with MLA, confirmed by pre-operative biopsy or postoperative pathological examination. Hematoxylin-eosin (HE) and immunohistochemical (IHC) stained slides were evaluated by two experienced pathologists specializing in gynecological pathology at the Department of Pathology. All clinicopathological data were collected and analyzed.

Clinicopathological data collection

Clinicopathological data were collected and recorded by designated gynecological oncologists. The data included age at diagnosis, primary symptoms, tumor biomarkers, pathological findings, tumor metastasis, type of surgery, adjuvant treatment, FIGO stage, presence or absence of recurrences, recurrence site, tumor progression, and survival outcomes. PFS was calculated from the date of diagnosis to the date of recurrence or death (if no recurrence occurred). Follow-up time was defined as the date of the last known follow-up or death.

Immunohistochemical staining evaluation

All tissue samples were fixed in paraformaldehyde and embedded in paraffin. Paraffin-embedded blocks were sectioned into 4 μ m slices. IHC staining was performed using an automated slide staining system (BenchMark Ultra, Roche) and the ultra-View universal DAB detection kit. IHC staining results were evaluated by two experienced gynecological pathologists. Antibody information is presented in Table 1.

KRAS mutation test

DNA was isolated from 4 μ m thick slices using a nucleic acid extraction kit (FFPE DNA, Omega Bio-Tek, USA). KRAS mutations were tested using the Human KRAS Gene Mutation Detection Kit (Amoy Diagnostics Co., Ltd., Xiamen, China). Protocols were executed according to the kit instructions [17, 18]. Quantitative real-time PCR was performed following established protocols from previous studies [19, 20].

Ethical approval

Ethical approval was obtained from the Ethics Committee of the First Affiliated Hospital of Zhengzhou University (2023-KY-0563-001). Informed consent was obtained from all patients and/or their families.

Statistical analysis

Clinicopathological data were summarized using descriptive statistics. Non-normally distributed variables were expressed as medians, while normally distributed continuous variables were reported as means $\pm$ standard deviation (SD). All statistical analyses were conducted using GraphPad Prism 10.1 software. Survival analyses were performed using SPSS version 26.0 and GraphPad Prism version 10.1. Kaplan-Meier curves were generated to estimate PFS, and two-sided 95% confidence intervals were calculated.

Results

This study enrolled 11 patients, with a mean age of 62.18 ± 9.24 years (range, 48–74). Over half of the patients were classified as either overweight ($n = 5$, $25 < \text{BMI} \leq 30$) or obese ($n = 1$, $30 < \text{BMI} \leq 40$). All cases, except for cases 3 and 6, were classified according to FIGO stages. Among the staged cases, 78% (7/9) were diagnosed at advanced FIGO stages (stage II–IV). Case 3 could not be staged due to the absence of lymph node dissection, which precluded the determination of lymph node metastasis. Case 6 was diagnosed with MLA via biopsy and declined

Table 1. List of antibodies

Antibody	Manufacture	Cloning information	Cat No.
Anti-ER antibody	Roche, Germany (RTU)	SP1	790-4325
Anti-PR antibody	Roche, Germany (RTU)	1E2	790-4296
Anti-GATA3 antibody	Jie Hao, China (RTU)	L50-823	GM-0091
Anti-CD10 antibody	Zhongshan Goldenbridge, China (RTU)	polyclonal	ZM-0283
Anti-TTF1 antibody	Maixin Biotech, China (RTU)	MX011	MAX-0677
Anti-PAX8 antibody	Zhongshan Goldenbridge, China (RTU)	OTI6H8	ZM-0468
Anti-AE1/AE3 antibody	Maixin Biotech, China (RTU)	AE1/AE3	Kit-0009
Anti-Vimentin antibody	Zhongshan Goldenbridge, China (RTU)	UMAB159	ZM-0260
Anti-P53 antibody	Zhongshan Goldenbridge, China (RTU)	DO-7	ZM-0408
Anti-P16 antibody	Roche, Germany (RTU)	E6H4	705-4713
Anti-Ki-67 antibody	Gene Tech, China (RTU)	GM027	GT209407

Abbreviations: ER: Estrogen receptor; PR: Progesterone receptor; GATA3: GATA-binding protein 3; TTF-1: Thyroid transcription factor-1; PAX8: Paired box 8.

Table 2. Demographics and clinical characteristics in patients with MLA

	Total (n = 11, Mean $\pm$ SD, range)
Age (years)	11 (62.18 $\pm$ 9.24, range, 48–74)
<60	4 (52.25 $\pm$ 3.50, range, 48–56)
$\geq$ 60	7 (67.86 $\pm$ 5.73, range, 60–74)
BMI	
Underweight (<18.5)	0
Normal (18.5 $\leq$, $\leq$ 25)	5
Overweight (25 $\leq$, $\leq$ 30)	5
Obese (30 $\leq$, $\leq$ 40)	1
Morbidly obese ($\geq$ 40)	0
FIGO stage (at initial diagnosis)	
I	2
II	0
III	3
IV	4
Metastasis	
Lymph node metastasis	6
Distant metastasis	4
Survival	
Alive	11
Dead	0

Abbreviations: MLA: Mesonephric-like adenocarcinoma; BMI: Body mass index; SD: Standard deviation; FIGO: International Federation of Gynecology and Obstetrics; LNM: Lymph node metastasis; DM: Distant metastasis.

treatment, thus preventing staging. Seven patients underwent pelvic lymph node dissection, with postoperative pathology confirming lymph node metastasis in six cases. At the initial hospital visit, four patients presented with distant metastasis. [Tables 2 and 3](#) summarize these findings.

The most common clinical manifestations included postmenopausal bleeding, lower abdominal pain, pelvic mass, cough, productive cough, and blood-tinged sputum. Of these,

postmenopausal bleeding was the most prevalent, occurring in 55% (6/11) of cases. Case 9 exhibited cough, productive cough, and blood-tinged sputum due to lung metastasis. Among the patients who received lymph node dissection, 86% (6/7) showed lymph node metastasis. One patient (case 6) declined treatment, and another patient (case 9) received initial treatment at a different hospital, resulting in unclear information regarding lymph node metastasis. A total of six cases (cases 3, 4, 5, 7, 8, and 9) experienced distant recurrence during follow-up, with two cases (case 4 and case 9) presenting distant recurrence at their first visit to our hospital. Notably, case 9, which presented with lung recurrence, underwent basal segment resection of the left lower lobe and mediastinal lymph node dissection five years after the initial surgery. Multivisceral metastases were identified in three cases (cases 3, 4, and 8), with lung metastases being the most common distant metastasis (45%, 5/11). The median PFS was 16 months (95% confidence intervals: 6–26). Currently, all 11 patients are alive and well. These results are displayed in [Table 3](#) and [Figures 1–3](#). Kaplan–Meier curves are presented in [Figure 4](#).

Plasma samples from all patients were collected for tumor biomarker analysis. Elevated levels of cancer antigen 125 (CA125) and cancer antigen 199 (CA199) were found in 55% and 36% (4/11) of cases, respectively. Additionally, vascular endothelial growth factor (VEGF) levels were elevated in 67% (4/6) of cases. Furthermore, 30% (3/10) and 27% (3/11) of cases showed elevated levels of human epididymis protein 4 (HE4) and carcinoembryonic antigen (CEA), respectively. These results are summarized in [Table 4](#).

All tumors were negative for PR. The majority of cases (10/11) were also negative for ER. Most cases were positive for “mesonephric-like” markers GATA-binding protein 3 (GATA-3) (100%, 11/11), TTF-1 (91%, 10/11), and CD 10 (82%, 9/11). All patients tested positive for the “Müllerian marker” PAX-8; 90% (9/10) of patients exhibited positivity for P16; and 91% (10/11) of patients showed a wild-type P53 immunostaining pattern. P53 mutations were detected in only one case (case 3).

Table 3. Clinical characteristics in patients, treatment and prognosis with endometrial MLA

Case	Age	Symptom	Initial stage	Metastasis	Surgery	Adjuvant treatment	PFS (mo)	Recurrence	Alive/Dead	Follow-up time (mo)
1	72	Postmenopausal bleeding	IIIC1	PLN	TH, BSO, PLND	No	NA	NA	Alive	36
2	64	Postmenopausal bleeding	IIIC1	PLN	TH, BSO, PLND, PALND	Yes	NA	NA	Alive	36
3	70	Lower abdominal pain	NA	NA	TH, BSO	Yes	10	Liver, lung, bone	Alive	30
4	54	Postmenopausal bleeding	IVA	PLN, PALN, bladder	TH, BSO, PLND, PALND	Yes	16	Lung, liver, spleen, brain	Alive	41
5	51	Lower abdominal pain	IVA	PLN, rectum	TH, BSO, PLND, PALND, RSE	Yes	10	Lung	Alive	15
6	74	Postmenopausal bleeding	NA	NA	NA	No	NA	NA	Alive	5
7	62	Intrauterine space-occupying lesion	IA	No	TH, BSO, PLND, PALND	Yes	27	Lung	Alive	32
8	73	Postmenopausal bleeding	IA	NA	TH, BSO	Yes	2	Multiple bone metastases	Alive	7
9	56	Cough, productive cough, blood-tinged sputum	IVB	lung	BSLLL, MLND	NA	48	Lung	Alive	56
10	60	Lower abdominal pain, Postmenopausal bleeding	IIIC1	PLN	TH, BSO, PLND	Yes	8	No	Alive	8
11	48	Pelvic mass	IVB	RO, PLN, PALN, LFT, PE	TH, BSO, PLND, PALND, OM	Yes	1	No	Alive	1

Symptom: Symptom onset to first medical visit. Adjuvant treatment: chemotherapy with or without radiation. Chemotherapy is platinum-based therapies combined with paclitaxel. Abbreviations: TH: Total hysterectomy; BSO: Bilateral salpingo-oophorectomy; PLND: Pelvic lymph node dissection; PALND: Para-aortic lymph node dissection; RSE: Rectosigmoidectomy; RO: Right ovary; LFT: Left fallopian tube; PE: Peritoneum; OM: Omentectomy; BSLLL: Basal segment of the left lower lobectomy; MLND: Mediastinal lymph node dissection.

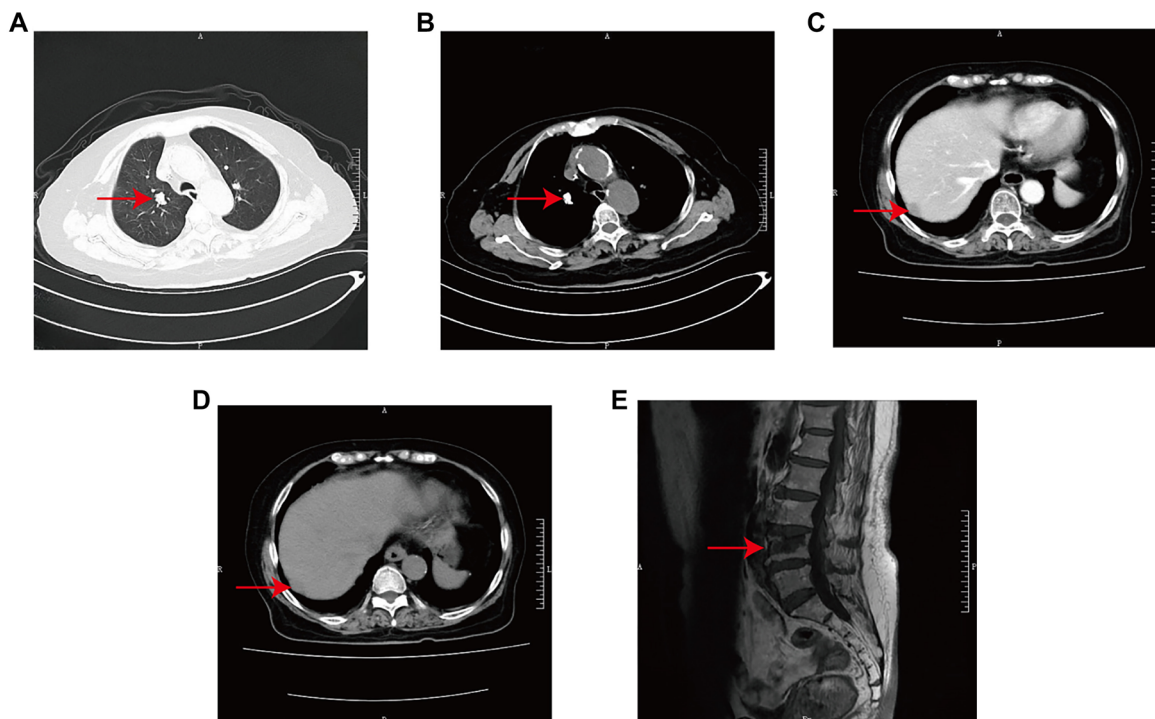

Figure 1. Radiographic data from case 3—CT and MRI images. These radiographic findings indicate the presence of metastases in the liver, lungs, and bones. (A) CT image using the lung window, showing lung metastasis (arrow). (B) CT image using the mediastinal window, also revealing lung metastasis (arrow). (C) Cross-sectional contrast-enhanced arterial phase CT of the abdomen, demonstrating liver metastasis (arrow). (D) Cross-sectional contrast-enhanced venous phase CT of the abdomen, further confirming liver metastasis (arrow). (E) Sagittal MRI images, highlighting vertebral metastasis (arrow). Abbreviations: CT: Computed tomography; MRI: magnetic resonance imaging.

Table 4. Serum tumor biomarkers in patients at initial diagnosis

Case	CA-125 U/mL (0.01–35)	CA-199 U/mL (0.01–37)	CEA ng/mL (0–5)	HE4 pmol/L (0–140)	SCC ng/mL (<2.5)	VEGF pg/mL (0–160)	AFP ng/mL (0–10)
1	30.57	23.87	0.94	127	0.796	754.89 ↑	1.61
2	106.30 ↑	43.14 ↑	10.31 ↑	107.80	1.222	20.80	2.38
3	738.00 ↑	48.60 ↑	2.64	456 ↑	9.064 ↑	683.11 ↑	4.52
4	182.70 ↑	4.387	0.31	127.10	0.87	NA	3.70
5	151.00 ↑	937.00 ↑	5.09 ↑	777.00 ↑	0.971	330.20 ↑	1.30
6	29.80	8.47	0.81	114.00	1.02	NA	1.77
7	7.23	6.22	0.81	101.20	1.40	54.30	1.84
8	15.40	15.20	3.57	75.90	0.371	NA	4.61
9	10.40	15.00	1.82	NA	NA	NA	2.04
10	73.10 ↑	570.00 ↑	7.64 ↑	147.00 ↑	0.198	>800 ↑	3.44
11	378.00 ↑	3.75	0.43	87.90	NA	NA	0.97

Abbreviations: CEA: Carcinoembryonic antigen; HE4: Human epididymis protein 4; SCC: Squamous cell carcinoma antigen; VEGF: Vascular endothelial growth factor; AFP: Alpha-fetoprotein.

Figure 5 illustrates the pathological features from case 5, while Figure 6 shows weak positivity for ER and negativity for PR in case 6. Among the 11 cases, five underwent KRAS mutation testing, with mutations detected in all of them (p.G12D, 2/5; p.G12A, 1/5; p.G12V, 1/5; p.G13D, 1/5). These results are presented in Table 5.

Discussion

Endometrial MLA is a rare gynecological malignancy first described in 2016 by McFarland et al. [7]. The World Health Organization (WHO) has recognized MLA as a novel pathological classification of female genital tumors [8]. Due to its rarity, the clinical behavior, pathological features, treatment options,

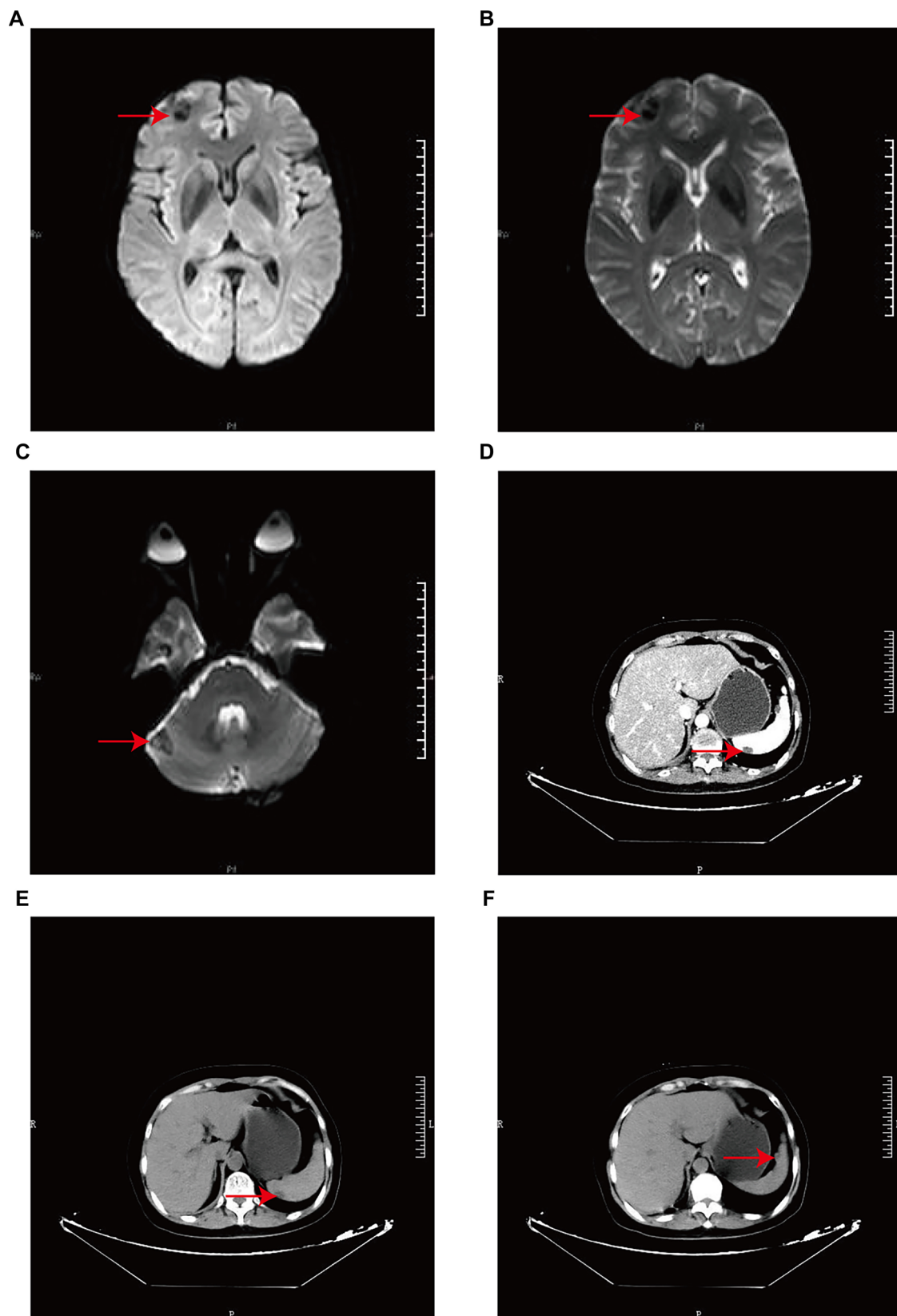

Figure 2. Radiographic data from case 4. CT and MRI images. The radiographic data illustrate the presence of metastases in both the brain and spleen. (A–C) MRI images reveal metastatic activity in the brain. (D) Cross-sectional contrast-enhanced arterial phase CT of the abdomen shows metastasis in the spleen (arrow). (E–F) Cross-sectional contrast-enhanced venous phase CT of the abdomen further confirms the presence of metastasis in the spleen (arrow). Abbreviations: CT: Computed tomography; MRI: magnetic resonance imaging.

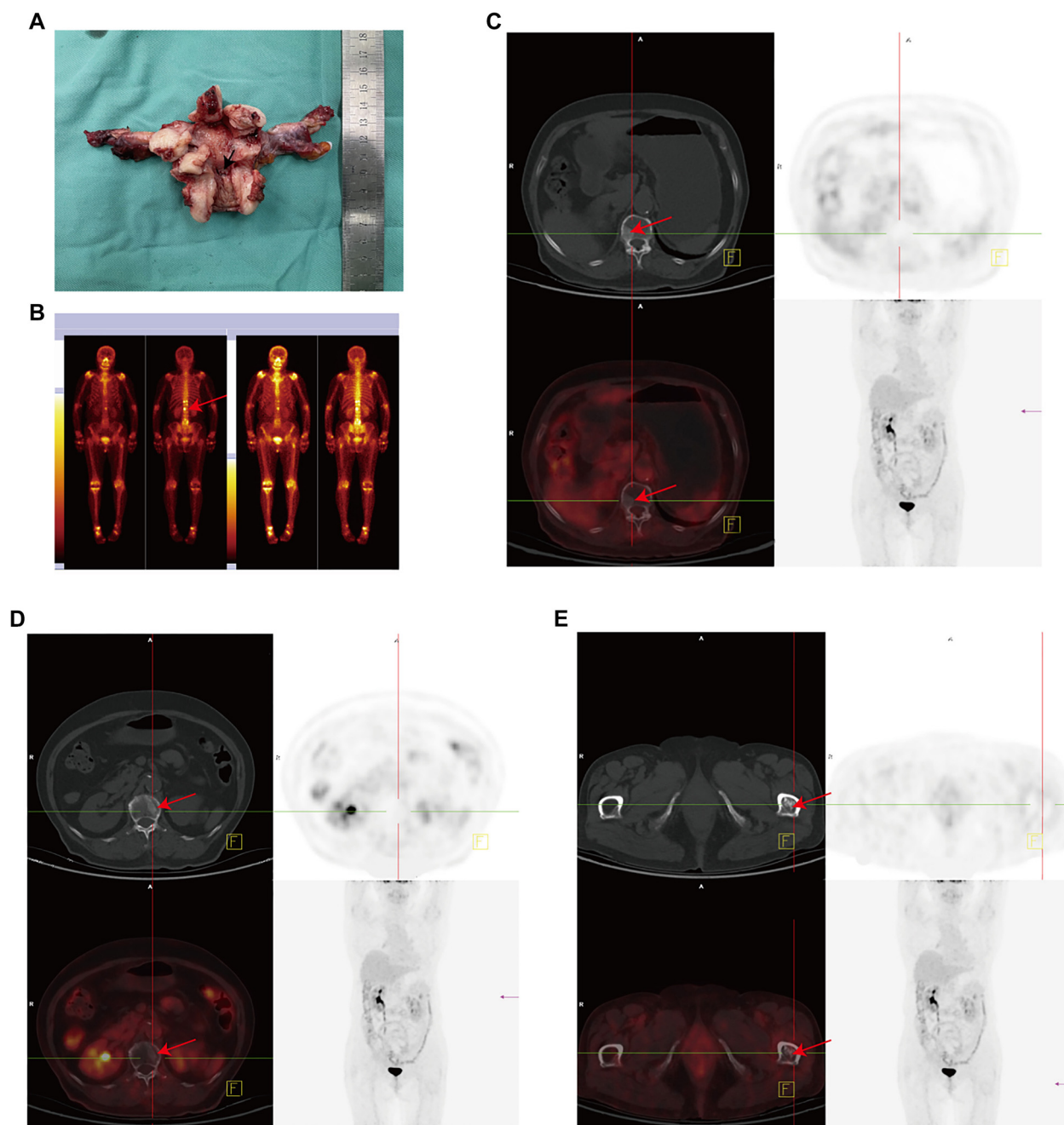

Figure 3. Surgical resection specimen and radiographic data from case 8. This figure presents SPECT and PET-CT images, illustrating that metastasis has occurred in bone. (A) The surgical procedure included hysterectomy and bilateral salpingo-oophorectomy, with lesions indicated by arrows. (B) The SPECT image reveals multiple bone metastases. (C–E) The PET-CT images further confirm the presence of multiple bone metastases. Abbreviations: SPECT: Single photon emission computed tomography; PET-CT: Positron emission tomography-computed tomography.

and prognosis of endometrial MLA remain poorly understood. This single-center retrospective study aimed to examine the clinicopathological features and prognosis of 11 patients with endometrial MLA to further elucidate the molecular mechanisms underlying this condition.

A previous study reported seven cases of endometrial MLA among 237 consecutive EC cases [21], representing an incidence of 3% (7/237); another retrospective study identified an incidence of 0.7% (4/570) [9]. However, the precise incidence of

endometrial MLA remains unknown. In this study, we collected data from 11 endometrial MLA cases with ages ranging from 48 years to 74 years. Although endometrial MLA can occur at any age, the majority of patients are still post-menopausal females [15, 22]. Most patients initially visited the hospital presenting with postmenopausal irregular vaginal bleeding [23]. Our data showed that 55% (6/11) of cases comprised visits for postmenopausal bleeding. Previous studies also indicated that 67% (6/9) of patients had postmenopausal bleeding [23, 24].

Table 5. Histopathological features, immunohistochemical staining, and targeted sequencing results

	Case										
	1	2	3	4	5	6	7	8	9	10	11
ER	–	–	–	–	–	W	–	–	–	–	–
PR	–	–	–	–	–	–	–	–	–	–	–
GATA3	F	+	+	P	F	F	W	P	+	Fe	F
TTF1	F	+	F	F	F	P	–	P	+	P	F
CD10	–	+	+	W	+	F	P	P	+	+	–
PAX8	+	+	+	+	+	+	+	+	+	+	+
P16	P	P	+	P	–	P	+	P	NA	P	P
P53	WT	WT	+	WT	WT	WT	WT	WT	WT	WT	WT
AE1/AE3	+	+	NA	+	+	+	+	+	+	+	+
WT1	–	–	–	–	–	NA	–	–	NA	–	–
Vimentin	P	P	+	NA	P	NA	–	P	+	–	–
Ki-67	15%+	10%+	60%+	70%+	20%+	80%+	60%+	60%+	25%+	30%+	30%+
KRAS mutation	NA	NA	p.G12D	NA	p.G12D	p.G12A	NA	NA	p.G12V	NA	p.G13D

Abbreviations: ER: Estrogen receptor; PR: Progesterone receptor; GATA3: GATA-binding protein 3; TTF-1: Thyroid transcription factor-1; CD10: Cluster of differentiation 10; PAX8: Paired box 8; WT1: Wilms tumor 1; WT: Wild type; NA: Not available; P: Partial positive; F: Focal positive; W: Weakly positive; Fe: Few positive.

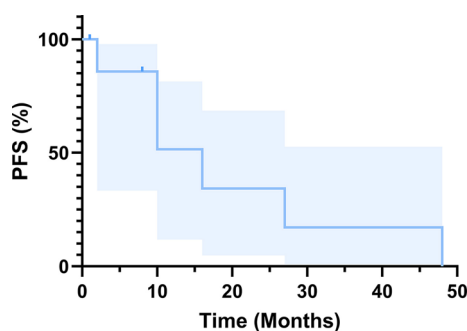

Figure 4. Kaplan–Meier curve for PFS over time. Survival analysis was performed using the Kaplan–Meier method to estimate PFS. Abbreviations: PFS: Progression-free survival.

Additionally, over half of the cases were classified as overweight ($n = 5$) or obese ($n = 1$). Our findings suggest that obesity may be a significant risk factor for endometrial MLA; however, this hypothesis requires validation through further studies.

We diagnosed 78% (7/9) of patients at an advanced FIGO stage (stages II–IV). Staging could not be established for case 3 (which lacked lymph node dissection) and case 6 (diagnosed with MLA via biopsy and who declined treatment). In case 8, preoperative imaging analysis indicated no lymph node or distant metastasis; thus, total hysterectomy and bilateral salpingo-oophorectomy were performed without pelvic or para-aortic lymph node dissection. However, multiple bone metastases were identified two months post-surgery through positron emission tomography-computed tomography (PET-CT) (Figure 3). These findings suggest that endometrial MLA is highly malignant and predisposed to early metastasis. The median PFS was 16 months (95% confidence interval: 6–26). All patients are currently alive and in good health.

Pors et al. reported 58% (25/43) of patients with an advanced FIGO stage [10], with a median PFS of 21 months. Kim et al. [16] reported 57% (4/7) of patients at an advanced FIGO stage with a median PFS of 8 months. Elsewhere, the prognosis of 23 endometrial MLA patients was analyzed and median PFS of 18.2 months, and 70.6 months were reported in endometrial endometrioid carcinoma [25]. All these results indicated that endometrial MLA might be more aggressive than endometrioid carcinoma. To date, there is insufficient well-documented evidence to establish a definitive prognosis. Although age might be a high-risk factor for endometrial MLA, it was not significantly different for OS and PFS between stage I–II and stage III–IV [10]. Collectively, these findings indicate that endometrial MLA often presents at an advanced stage, has a poorer prognosis, and is prone to recurrence. Given its rarity and the limited number of reported cases, the outcomes of endometrial MLA remain unclear, necessitating further investigation and more robust evidence-based clinical research.

Elevated CA125 and CA199 levels were observed in 55% (6/11) and 36% (4/11) of cases, respectively. Thus, CA125 and CA199 may play a role in the early diagnosis of endometrial MLA. Prior studies have also indicated that CA125, CA199, and ubiquitin-specific protease 31 (USP31) may be associated with prognosis [20, 24, 26]. Notably, elevated VEGF was detected in 67% (4/6) of cases. However, further studies are essential to determine whether these markers can serve as reliable diagnostic and prognostic biomarkers.

Case 9 was diagnosed with endometrial cancer four years prior and underwent surgical treatment at another facility. Postoperative pathological findings confirmed uterine endometrial endometrioid carcinoma. The patient experienced lung recurrence a few months ago and received surgical

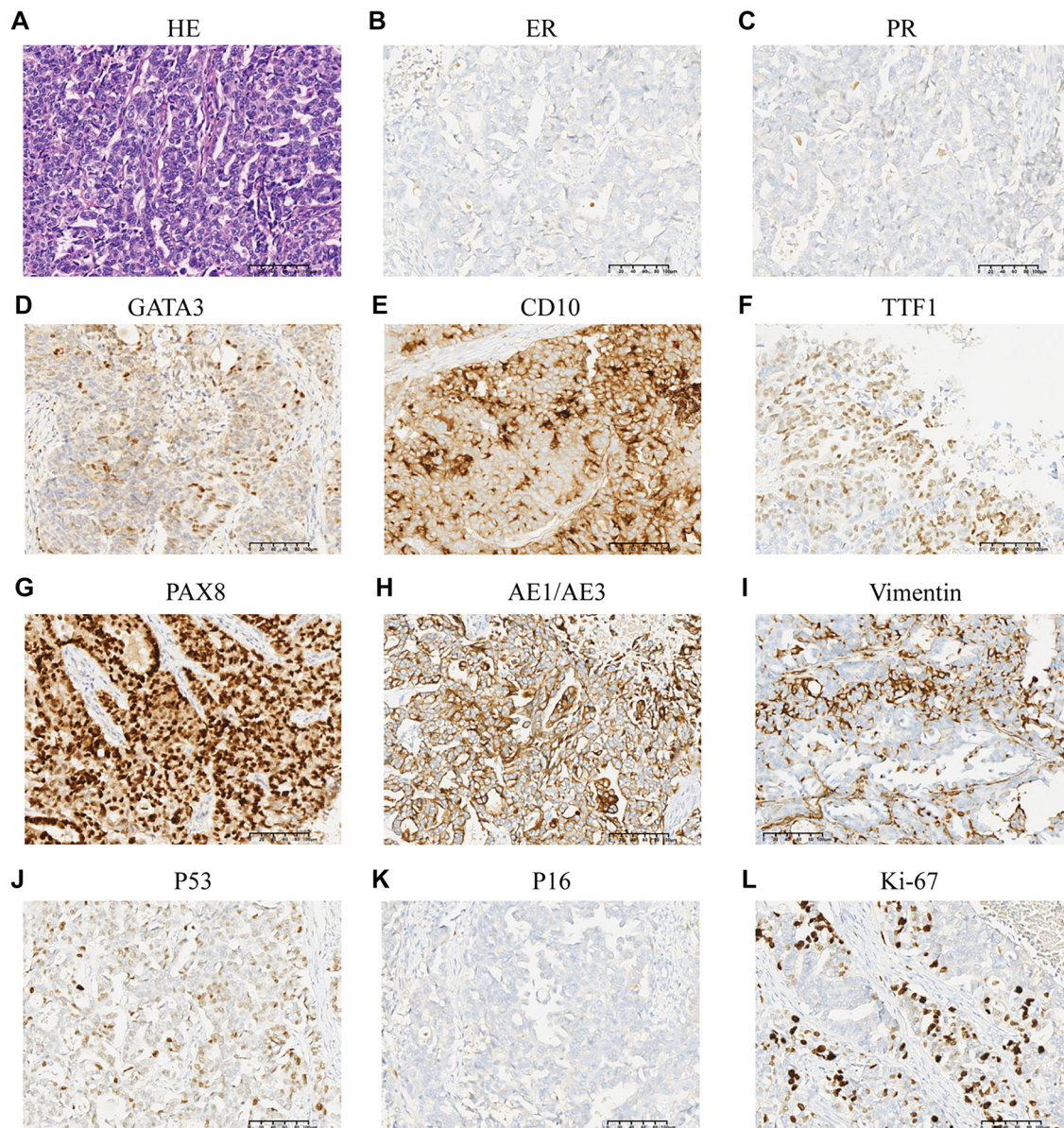

Figure 5. HE staining and immunohistochemical staining of case 5. ER and PR were negative. (A) HE staining; (B) ER negative; (C) PR negative; (D) GATA3 positive; (E) CD10 positive; (F) TTF1 positive; (G) PAX8 positive; (H) AE1/AE3 positive; (I) Vimentin positive; (J) P53 wild type; (K) P16 negative; (L) Ki-67 20% positive. Abbreviations: ER: Estrogen receptor; PR: Progesterone receptor; GATA3: GATA-binding protein 3; CD: Cluster of differentiation; TTF-1: Thyroid transcription factor-1; PAX8: Paired box 8; HE: Hematoxylin and eosin.

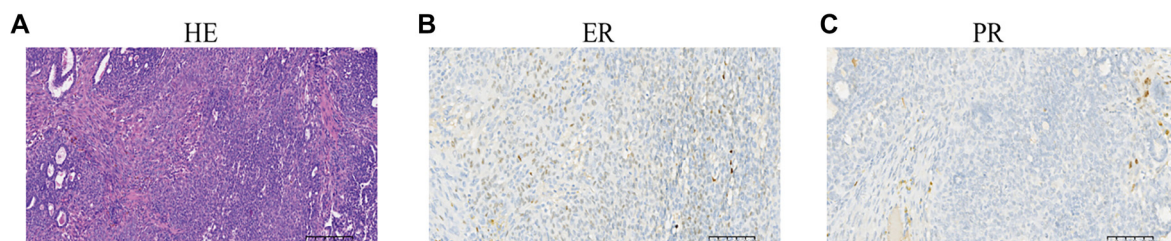

Figure 6. HE staining and immunohistochemical staining of case 6. PR was negative, and ER was weakly positive. (A) HE staining; (B) ER weakly positive; (C) PR negative. Abbreviations: ER: Estrogen receptor; PR: Progesterone receptor.

intervention. Pathological findings indicated that the MLA originated in the female genital tract. It is believed that the initial pathological diagnosis may have been a misdiagnosis. Due to the

absence of initial slides from the primary tumor, we are unable to reevaluate the pathological types of the primary tumor. The likelihood of a new pathological type emerging four years

post-surgery is very low. Given that endometrial MLA is a rare histologic subtype recently classified as a novel pathological entity, misdiagnosis may occur due to insufficient understanding of this subtype. Based on these considerations, we believe that the initial pathological diagnosis was likely erroneous.

According to previous studies, endometrial MLA displays a variety of architectures, including ductal, tubular, papillary, retiform, solid, and sex cord-like patterns, which may contribute to misdiagnosis [10, 24, 27, 28]. Table 5 summarizes the results of immunohistochemical staining. All tested cases were positive for the “mesonephric-like” marker GATA-3 and the “Müllerian marker” PAX-8. Positive results for the “mesonephric-like” markers TTF1 and CD10 were found in 91% (10/11) and 82% (9/11) of patients, respectively. Moreover, all tested patients were PR-negative, and 91% were ER-negative. A weakly ER-positive result was noted in Case 6 (Figure 6). Consistent with the literature, ER positivity may be focal or partial in a small subset of endometrial MLA patients, indicating that ER positivity should not be used as a criterion for excluding MLA. Additionally, WT1 was negative in nearly all patients, aligning with previous findings [20]. Recent studies have indicated that papillary and ductal patterns are frequently overlooked, recommending a low threshold for performing GATA3, TTF1, and ER testing in such cases [29]. Some patients underwent testing for P53 mutations, with only one case (Case 3) exhibiting a P53 mutation. Prior research has summarized 25 cases of endometrial MLA and 19 cases of ovarian MLA, revealing a wild-type P53 expression pattern in nearly all patients, with only a few exhibiting P53 mutations [20, 30].

Furthermore, five patients underwent KRAS mutation testing, with all five (100%) presenting with KRAS mutations: p.G12D in 2/5; p.G12A in 1/5; p.G12V in 1/5; and p.G13D in 1/5. Previous research has shown that 83% (5/6) of endometrial MLA patients have KRAS mutations [16]. Additionally, KRAS mutations have been identified in 82% (23/28) of ovarian MLA patients [20]. Several larger studies have reported KRAS mutation rates ranging from 76% to 89% [5, 10, 25, 31]. These findings suggest that KRAS mutations are prevalent in endometrial MLA and may play a significant role in its onset and development.

Although most patients are diagnosed at an advanced stage, surgical resection remains the primary treatment option for those who meet surgical criteria. Postoperative chemoradiotherapy has been shown to improve prognosis. Advances in the molecular classification of EC have facilitated more precise treatment [32]. Currently, a combination of platinum and paclitaxel is the standard chemotherapeutic regimen for endometrial MLA. The common occurrence of KRAS mutations in endometrial MLA indicates that targeted KRAS therapy could enhance prognosis. However, effective KRAS-targeted therapies remain elusive due to the challenges of targeting “undrugable” mutations. Researchers have proposed that selectively inhibiting downstream targets of KRAS may represent a promising therapeutic avenue [33]. Recent studies suggest that T-cell receptor-engineered T-cell therapy targeting mutant KRAS proteins may offer another potential treatment option for patients with MLAs, with ongoing trials in other KRAS-mutated solid tumors [34]. Nevertheless, further research is warranted.

Conclusion

This study retrospectively examined the clinicopathological features and prognosis of 11 endometrial MLA patients, revealing that endometrial MLA may be associated with a poorer prognosis. All patients who underwent KRAS mutation testing exhibited KRAS mutations, indicating that KRAS may be a promising therapeutic target. Our findings enhance the understanding of endometrial MLA; however, the study has notable limitations, including a small sample size and a retrospective, single-center design. Therefore, the applicability of these results is restricted. Future research should focus on prospective studies with larger sample sizes and multi-center designs.

Acknowledgments

We acknowledge the Joint Funds of the National Science Foundation of China and the Henan Medical Science and Technology Research Program.

Conflicts of interest: Authors declare no conflicts of interest.

Funding: This study was approved by the Joint Funds of the National Science Foundation of China (No. U2004117) and the Henan Medical Science and Technology Research Program (No. LHGJ20220359).

Data availability: All data generated or analyzed in this study are included in this published article.

Submitted: 23 July 2025

Accepted: 27 October 2025

Published online: 05 November 2025

References

- [1] Siegel RL, Miller KD, Wagle NS, Jemal A. Cancer statistics, 2023. *CA Cancer J Clin* 2023;73:17–48. <https://doi.org/10.3322/caac.21763>.
- [2] Tian Y, Lai T, Li Z, Mao M, Jin Y, Liu Y, et al. Role of non-coding RNA intertwined with the Wnt/beta-catenin signaling pathway in endometrial cancer (review). *Mol Med Rep* 2023;28:150. <https://doi.org/10.3892/mmr.2023.13037>.
- [3] Zheng RS, Zhang SW, Sun KX, Chen R, Wang SM, Li L, et al. [Cancer statistics in China, 2016]. *Zhonghua Zhong Liu Za Zhi* 2023;45:212–20. <https://doi.org/10.3760/cma.j.cn112152-20220922-00647>.
- [4] Xu X, Lin H, Wright JD, Gross CP, Boscoe FP, Hutchison LM, et al. Association between power morcellation and mortality in women with unexpected uterine cancer undergoing hysterectomy or myomectomy. *J Clin Oncol* 2019;37:3412–24. <https://doi.org/10.1200/JCO.19.00562>.
- [5] Jung J, Noh JJ, Choi CH, Kim T, Lee J, Kim B, et al. Minimally-invasive versus abdominal hysterectomy for endometrial carcinoma with glandular or stromal invasion of cervix. *Front Oncol* 2021;11:670214. <https://doi.org/10.3389/fonc.2021.670214>.
- [6] Suryo Rahmanto Y, Shen W, Shi X, Chen X, Yu Y, Yu Z, et al. Inactivation of Arid1a in the endometrium is associated with endometrioid tumorigenesis through transcriptional reprogramming. *Nat Commun* 2020;11:2717. <https://doi.org/10.1038/s41467-020-16416-0>.
- [7] McFarland M, Quick CM, McCluggage WG. Hormone receptor-negative, thyroid transcription factor 1-positive uterine and ovarian adenocarcinomas: report of a series of mesonephric-like adenocarcinomas. *Histopathology* 2016;68:1013–20. <https://doi.org/10.1111/his.12895>.
- [8] McCluggage WG, Singh N, Gilks CB. Key changes to the World Health Organization (WHO) classification of female genital tumours introduced in the 5th edition (2020). *Histopathology* 2022;80:762–78. <https://doi.org/10.1111/his.14609>.
- [9] Kolin DL, Costigan DC, Dong F, Nucci MR, Howitt BE. A combined morphologic and molecular approach to retrospectively identify

- KRAS-mutated mesonephric-like adenocarcinomas of the endometrium. *Am J Surg Pathol* 2019;43:389–98. <https://doi.org/10.1097/PAS.0000000000001193>.
- [10] Pors J, Segura S, Chiu DS, Almadani N, Ren H, Fix DJ, et al. Clinicopathologic characteristics of mesonephric adenocarcinomas and mesonephric-like adenocarcinomas in the gynecologic tract: a multi-institutional study. *Am J Surg Pathol* 2021;45:498–506. <https://doi.org/10.1097/PAS.0000000000001612>.
 - [11] Pors J, Cheng A, Leo JM, Kinloch MA, Gilks B, Hoang L. A comparison of GATA3, TTF1, CD10, and calretinin in identifying mesonephric and mesonephric-like carcinomas of the gynecologic tract. *Am J Surg Pathol* 2018;42:1596–606. <https://doi.org/10.1097/PAS.0000000000001142>.
 - [12] Shen S, Rubinstein MM, Park KJ, Konner JA, Makker V. Sustained response to lenvatinib and pembrolizumab in two patients with KRAS-mutated endometrial mesonephric-like adenocarcinoma. *Gynecol Oncol Rep* 2021;37:100844. <https://doi.org/10.1016/j.gore.2021.100844>.
 - [13] Oaknin A, Tinker AV, Gilbert L, Samouelian V, Mathews C, Brown J, et al. Clinical activity and safety of the anti-programmed death 1 monoclonal antibody dostarlimab for patients with recurrent or advanced mismatch repair-deficient endometrial cancer: a nonrandomized phase 1 clinical trial. *JAMA Oncol* 2020;6:1766–72. <https://doi.org/10.1001/jamaoncol.2020.4515>.
 - [14] Makker V, Taylor MH, Aghajanian C, Oaknin A, Mier J, Cohn AL, et al. Lenvatinib plus pembrolizumab in patients with advanced endometrial cancer. *J Clin Oncol* 2020;38:2981–92. <https://doi.org/10.1200/JCO.19.02627>.
 - [15] Yano M, Shintani D, Katoh T, Hamada M, Ito K, Kozawa E, et al. Coexistence of endometrial mesonephric-like adenocarcinoma and endometrioid carcinoma suggests a Mullerian duct lineage: a case report. *Diagn Pathol* 2019;14:54. <https://doi.org/10.1186/s13000-019-0830-4>.
 - [16] Kim HG, Kim H, Yeo M, Won KY, Kim YS, Han GH, et al. Mesonephric-like adenocarcinoma of the uterine corpus: comprehensive analyses of clinicopathological, molecular, and prognostic characteristics with retrospective review of 237 endometrial carcinoma cases. *Cancer Genom Proteom* 2022;19:526–39. <https://doi.org/10.21873/cgp.20338>.
 - [17] Yang Y, Shi C, Sun H, Yin W, Zhou X, Zhang L, et al. Elderly male smokers with right lung tumors are viable candidates for KRAS mutation screening. *Sci Rep* 2016;6:18566. <https://doi.org/10.1038/srep18566>.
 - [18] Jia Y, Jiang T, Li X, Zhao C, Zhang L, Zhao S, et al. Characterization of distinct types of KRAS mutation and its impact on first-line platinum-based chemotherapy in Chinese patients with advanced non-small cell lung cancer. *Oncol Lett* 2017;14:6525–32. <https://doi.org/10.3892/ol.2017.7016>.
 - [19] Deng L, Deng H, Lu C, Guo Y, Wang D, Yan C, et al. Mutations of EGFR or KRAS and expression of chemotherapy-related genes based on small biopsy samples in stage IIIB and IV inoperable non-small cell lung cancer. *J Cancer Res Clin Oncol* 2014;140:2097–105. <https://doi.org/10.1007/s00432-014-1751-y>.
 - [20] Koh HH, Park E, Kim H. Mesonephric-like adenocarcinoma of the ovary: clinicopathological and molecular characteristics. *Diagnostics (Basel)* 2022;12:326. <https://doi.org/10.3390/diagnostics12020326>.
 - [21] Mcmeekin DS, Trichter DL, Cohn DE, Mutch DG, Lankes HA, Geller MA, et al. Clinicopathologic significance of mismatch repair defects in endometrial cancer: an NRG oncology/gynecologic oncology group study. *J Clin Oncol* 2016;34:3062–8. <https://doi.org/10.1200/JCO.2016.67.8722>.
 - [22] Na K, Kim H. Clinicopathologic and molecular characteristics of mesonephric adenocarcinoma arising from the uterine body. *Am J Surg Pathol* 2019;43:12–25. <https://doi.org/10.1097/PAS.0000000000000991>.
 - [23] Ma T, Chai M, Shou H, Ru G, Zhao M. Mesonephric-like adenocarcinoma of uterine corpus: a clinicopathological and targeted genomic profiling study in a single institution. *Front Oncol* 2022;12:911695. <https://doi.org/10.3389/fonc.2022.911695>.
 - [24] Park S, Bae GE, Kim J, Kim H. Mesonephric-like differentiation of endometrial endometrioid carcinoma: clinicopathological and molecular characteristics distinct from those of uterine mesonephric-like adenocarcinoma. *Diagnostics (Basel)* 2021;11:1450. <https://doi.org/10.3390/diagnostics11081450>.
 - [25] Euscher ED, Bassett R, Duose DY, Lan C, Wistuba I, Ramondetta L, et al. Mesonephric-like carcinoma of the endometrium: a subset of endometrial carcinoma with an aggressive behavior. *Am J Surg Pathol* 2020;44:429–43. <https://doi.org/10.1097/PAS.0000000000001401>.
 - [26] Huang Y, Jiang P, Chen Y, Wang J, Yuan R. Systemic analysis of the expression and prognostic significance of USP31 in endometrial cancer. *Biomol Biomed* 2023;23:426–36. <https://doi.org/10.17305/bjbm.2022.8440>.
 - [27] Clement PB, Young RH, Keh P, Ostor AG, Scully RE. Malignant mesonephric neoplasms of the uterine cervix: a report of eight cases, including four with a malignant spindle cell component. *Am J Surg Pathol* 1995;19:1158–71. <https://doi.org/10.1097/00000478-199510000-00006>.
 - [28] Ferry JA, Scully RE. Mesonephric remnants, hyperplasia, and neoplasia in the uterine cervix: a study of 49 cases. *Am J Surg Pathol* 1990;14:1100–11. <https://doi.org/10.1097/00000478-199012000-00002>.
 - [29] Akbari A, Pors J, Lum A, Leung S, Cochrane D, Jamieson A, et al. Papillary and ductal patterns of mesonephric-like adenocarcinomas are often overlooked: a retrospective reevaluation of over 1000 endometrial carcinomas. *Histopathology* 2025;86:862–77. <https://doi.org/10.1111/his.15393>.
 - [30] Kim H, Na K, Bae GE, Kim H. Mesonephric-like adenocarcinoma of the uterine corpus: comprehensive immunohistochemical analyses using markers for mesonephric, endometrioid and serous tumors. *Diagnostics (Basel)* 2021;11:2042. <https://doi.org/10.3390/diagnostics11112042>.
 - [31] Da Silva EM, Fix DJ, Sebastiao APM, Selenica P, Ferrando L, Kim SH, et al. Mesonephric and mesonephric-like carcinomas of the female genital tract: molecular characterization including cases with mixed histology and matched metastases. *Mod Pathol* 2021;34:1570–87. <https://doi.org/10.1038/s41379-021-00799-6>.
 - [32] Wang J, Jiang G, Yan S, Tian Y, Jin Y, Fu H, et al. Molecular classification and fertility-sparing outcomes in endometrial cancer and atypical endometrial hyperplasia. *Biomol Biomed* 2025;26:471–82. <https://doi.org/10.17305/bb.2025.12445>.
 - [33] Sun Y, Peng W, He W, Luo M, Chang G, Shen J, et al. Transgelin-2 is a novel target of KRAS-ERK signaling involved in the development of pancreatic cancer. *J Exp Clin Cancer Res* 2018;37:166. <https://doi.org/10.1186/s13046-018-0818-z>.
 - [34] Ring KL, Mills AM, Howitt BE, Grisham RN, Euscher ED, Kim H, et al. Mesonephric-like adenocarcinoma of the female genital tract: Pathologic diagnosis, clinical outcomes, and novel therapeutics. *Gynecol Oncol* 2025;197:57–65. <https://doi.org/10.1016/j.ygyno.2025.04.583>.

Related articles

1. Metabolic dysregulation in obese women and the carcinogenesis of gynecological tumors: A review

Dragana Tomić Naglić et al., *Biomol Biomed*, 2024

2. Molecular classification and fertility-sparing outcomes in endometrial cancer and atypical endometrial hyperplasia

Jiayi Wang et al., *Biomol Biomed*, 2025