# OPTIC DISC ABNORMALITIES – DIAGNOSIS, EVOLUTION AND INFLUENCE ON VISUAL ACUITY

Sonja Cekić<sup>1\*</sup>, Gordana Stanković-Babić<sup>2</sup>, Zlatica Višnjić<sup>1</sup>, Ivan Jovanović<sup>3</sup>, Dijana Risimić<sup>4</sup>

- Department for retinal disorders, Eye Clinic, Clinic Centre Niš, Bulevar Dr Zorana Djindjića 48, 18 000 Niš, Serbia
- <sup>2</sup> Department for Children's Ophthalmology, Eye Clinic, Clinic Centre Niš, Bulevar Dr Zorana Djindjića 48, 18 000 Niš, Serbia
- <sup>3</sup> Department for Anatomy, Faculty of Medicine, Bulevar Dr Zorana Djindjića 81, 18 000 Niš, Serbia
- <sup>4</sup> Department for Medical retina, Clinic for Eye diseases, Clinic Centre Serbia, Pasterova 2, 11 000 Belgrade, Serbia
- \* Corresponding author

# **ABSTRACT**

Congenital abnormalities of the optic disc are not so rare. The etiology for the most of them is unknown. Visual acuity of affected eye may be minimally or severely affected, depending on the extent of lesion. All of these conditions can be unilateral or bilateral. Children who have unilateral optic disc abnormalities generally present during the preschool years with sensory esotropia. Visual acuity may be unaffected like in optic disc pit, optic disc drusen, fibre medullares, ect. However, during the evolution they may cause a decrease in visual acuity like serous retinal detachment in optic disc pit, atrophy or subretinal neovascularisation in optic disc drusen. Some of them like fibre medullares needs only a good diagnose and they do not have any evolution. Fluorescein angiography and ultrasonography may be crucial diagnostic procedures to discover some of them, like optic disc drusen. Optic disc abnormalities may be associated with other congenital disorders of the eye and often central nervous system malformations. Secondary they may be associated retinal detachment, retinochisis, macular edema, choroid neovascularisation and lipid exudation. Some of these conditions may be found on routine ophthalmologic exam such as optic disc drusen and fibre medullares and often are diagnostically problem.

The aim of our study was to present some of our cases with different optic disc abnormalities such as fibre medullares, optic disc coloboma, hypoplasio disci, optic disc drusen and optic disc pit.

KEY WORDS: ischemic stroke, risk factors, sex

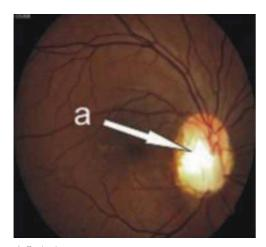

a) Optic pit

FIGURE 1. Optic disc pit on both eyes

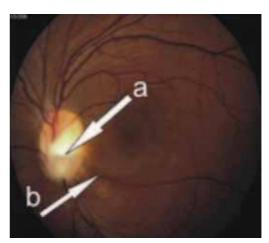

b) retinal detachment on left eye

# INTRODUCTION

The most of the congenital fundus abnormalities are caused by interruptions in the orderly development of the eye. The earliest recognizable structure associated with optic disc is primitive epithelial papilla. At or about the 17 mm stage, nerve fibers' grow from the retinal ganglion cells thought the primitive epithelial papilla into the optic stalk, and the optic nerve is thus formed (1). Congenital abnormalities of the optic disc are not so rare. The etiology for the most of them is unknown. Visual acuity of affected eye may be minimally or severely affected, depending on the extent of lesion (2). They may be associated with other congenital disorders of the eye and often central nervous system malformations. Secondary they may be associated retinal detachment, retinochisis, macular edema, choroidal neovascularisation and lipid exudation (3, 4, and 5). Some of these conditions may be found on routine

ophthalmologic exam such as optic disc drusen and fibre medullares and often are diagnostically problem. The aim of our study was to present different abnormalities of optic disc diagnostic approach and affection on visual acuity.

#### MATERIAL AND METHODS

During the period from 2006 until 2010, in 22 patients diagnosis of structural changes of optic disc has been made on department for retinal disorders and Children Ophthalmology on Eye Clinic Centre Niš, Serbia. Ophthalmologic exam of all patients obtained: visual acuity, biomicroscopy of anterior segment, applanation tonometry, indirect ophthalmoscopy, refractometry. Patients were examined in mydriasis. Visual acuity was taken by Snellen sings or in small children by pictures. All of them have been have been exam on fundus camera, and in all necessary cases the flourescein angiogra-

Congenital anomaly of optic disc —	Best corrected visual acuity by Snellen chart	
	Right eye	Left eye
Optic disc pit	0,3	1,0*
	0,2	1,0*
	0,3	0,6
Coloboma —	1,0	0,8
	Counting fingers on 1m	Counting fingers in 1m
Morning glory –	Counting fingers on 1m	1,0*
	Counting fingers on 2m	1,0*
Hipoplasio	1,0*	0,1
	0,2	1,0*
	0,1	1,0*
Fibre medullares	1,0	1,0,
Optic disc drusen	1,0	1,0

<sup>\*</sup>visual acuity on non affected eye

TABLE 1. Visual acuity in patients with different optic disc abnormalities by Snellens chart

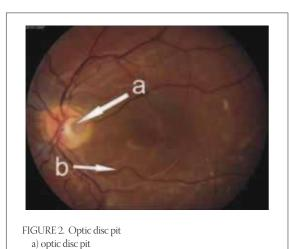

phy has been obtain. Photo fundus images have been taken by digital fundus camera. In some cases for diagnostically verification of condition A and B scan ultrasonography. Visual field has been done in some cases also.

b) retinal detachment

Optic disc pit was present on bout eyes in one patient (Figure 1). Bilateral involvement was also present in case of optic disc drusen in all diagnosed patients, as well as patients with fibrae medulares (Figure 1, 6b, 6c). Autofluorescence proved diagnose of optic disc drusen and fibre medullares (Figure 5 b, 6d, 6e). B scan ultrasonography detected small optic disc in patients with hypoplasio, as well as optic disc drusen, defect of the ocular bulb wall in patient with retinohoroidal coloboma and optic disc pit (Figure 8, 9, 10). Axial length was 17,8 mm in patient with hypoplasio of optic disc (Table 2).

# DISCUSSION

Congenital abnormalities of the optic disc are not so rare. The etiology for the most of them is unknown. Visual acuity of affected eye may be minimally or severely affected, depending on the extent of lesion (1,2, 3,4).

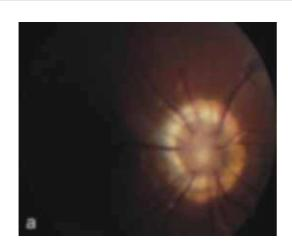

a) Morning glory syndrome left eye
 FIGURE 3. Morning glory syndrome

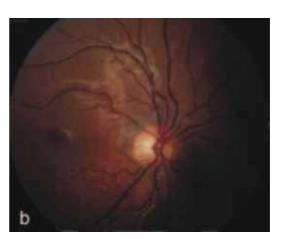

b) Normal configuration of optic disc on right eye

## **RESULTS**

Between 22 examined patients, 11 were male and 11 female. The age, in the moment of diagnose, was between 3 years to 56 years of life. The time of diagnose dependent on visual acuity (Table 1.), type of structure changes of optic disc and extension of lesson. Optic disc pits are involved with retinal detachment and reduced visual acuity, in all patients with this anomaly (Table 1.) (Figure 1, 2). Morning glory syndrome and hypoplasio of optic disc is also followed with low visual acuity (Table 1.) (Figure 3, 4). While, patients with optic disc drusen and fibre medullares were with good visual acuity (Figure 5, 6). Visual acuity is depending on extent of lesion in patients with optic disc coloboma (Figure 7).

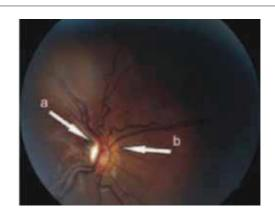

FIGURE 4. Hypoplasio of optic disc a) Colour photography of fundus b) Golden ring sign

Congenital anomaly of optic disc	Right eye axial lenght mm	Left eye axial lenght mm
Optic disc pit	21,12	21,10
	21,14	21,08
	20,94	20,98
Coloboma -	21,60	21,16
	29,90	32,0
Morning glory -	21,22	21,23
	21,18	21,14
Hipoplasio -	17,8	20,80
	20,18	18,14
	19,80	
Fibre medullares	22,12	22,12
	20,10	20,12
	20,14	22,12
	21,56	21,12
	21,07	21,12
Optic disc drusen - - - - - -	21,22	21,21
	20,18	20,22
	21,34	21,34
	20,96	20,97
	20,25	20, 35
	22,14	22,12
	21,13	21,13
	19,95	19,99

TABLE 2. Axial lenght

All of these conditions can be unilateral or bilateral. They may be associated with other congenital disorders of the eye and often central nervous system malformations. Some of these conditions may be found on routine ophthalmologic exam such as optic disc drusen and fibre medullares and often are diagnostically problem. All optic disc abnormalities have their specific features as follows.

# Optic disc pit

Congenital pits of the optic nerve head appear as a round or oval localized depressions within the optic disc. The condition is caused by an occlusion defect in the embryonic ventral fissure of the optic nerve (1, 5). Over one-half are positioned temporally on the nerve head, while about one-third are located more centrally on the disc(8,9). Optic pits range in size from 0,1 to 0,7 disc diameters along their widest dimensions and may be as deep as 25D, although the mean depth is about 5 D (4.8). In colour, the pits may be grey (60%), yellow (30%), or black (10%). The border maybe rose as a result of pigment changes. The base of the pit may to pulsate. Bilateral involvement is seen in about 15% of patients (Figure 1). In those with unilateral pits, the optic disc itself is larger in the affected eye. There is usually one pit per optic disc although two or three occasionally occur (8). Petersen first realized the association between congenital optic pits and serous retinal detachment (7). The serous retinal detachment is usually confined to the macular region and rarely exceeds 1,5mm in height. About 40% of pits reported have been noted to have such a non-rhegmatogenous detachment. The great majority of detachments are seen in eyes with temporally located pits, and the mean age at onset is about 30 years (9). In about 25% of eyes with a detachment a lamellar or full-thickness macular hole will develop. Approximately one-third of these eyes have subretinal precipitates on the outer surface of the detached retina (5, 8). The etiology of the subretinal fluid is contra verse (5, 6, 7, 8).

#### Optic Disc Drusen

Drusen of the optic disc consist of hyaline bodies, are often partly calcified, and are located anterior to the lamina cribrosa. They develop due to an abnormal intracellular metabolism with calcification of the mitochondria (10). Drusen are bilateral in 69-73% of cases. They are

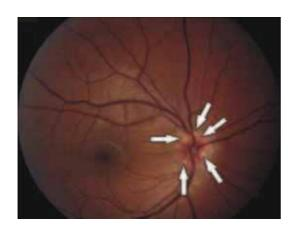

a) colour fundus photography

FIGURE 5. Optic disc drusen

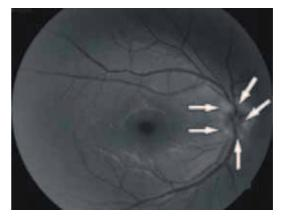

b) autoflourescence

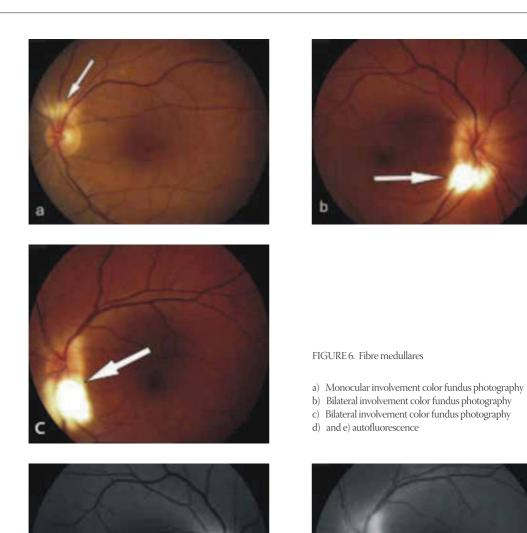

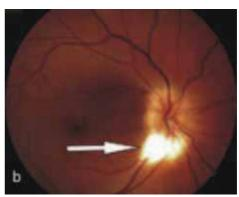

- d) and e) autofluorescence

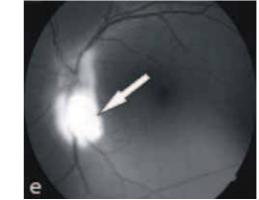

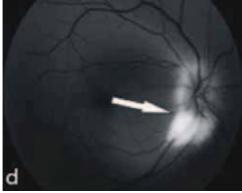

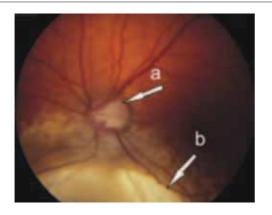

FIGURE 7. Optic disc Coloboma a) optic disc coloboma b) retinochoroidal coloboma

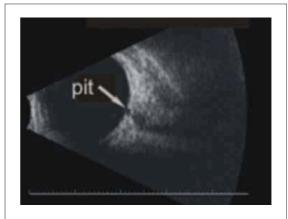

FIGURE 8. Ultrasound B scan optic disc pit

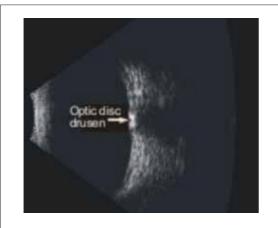

FIGURE 9. Ultrasound B scan optic disc drusen

probably already present at birth and are first clinically observed at the age of six (3). They may be associated with acqured diseases (hypertension, vessel occlusion, chorioretinitis) or with hereditary degenerative diseases (phacomatoses). Visual field defect are non-specific (Figure 11). Reduction of visual acuity as result of growth of the drusen, with pressure on the axons may occur (11). A narrow scleral canal, a prominent optic disc, and possibly dilatated capillaries are clinically visible. Hemorrhage on the edge of the optic disc occurs in 14% and shunt vessels in 7% of cases. Rarely, juxtapapillary subretinal hemorrhage occurs. The long-term prognosis is relatively good.

# Fibre Medullares

The condition is caused by myelinaed axons of the retinal ganglion cells in the optic nerve and and

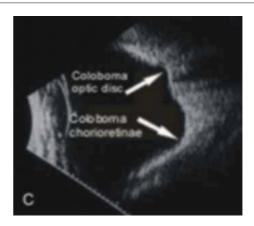

FIGURE 10. Ultrasound B.scan of optic disc coloboma and retinochoroidal coloboma

retina areas. Myelinisation occasionally extends past the lamina cribrosa along the nerve fibres of the optic nerve head and the sensory retina (12, 13). This development anomaly is found in less than 1%. It is bilateral in 20 % of cases, and the men are more often affected than women. In our patients, two were women and three men. The myelin sheaths surrounding the nerve fibres of the optic disc and retina have an opaque white appearance. Small areas of myelinated nerve fibres remote from optic disc are less frequent finding. The myelinated nerve fibres show discrete hypofluorescence due to blockage of choroidal fluorescence (13, 14, 15).

# Hypoplasio

Typically, a hypoplastic optic disc appears small and pale. It is partially or totally surrounded by a yellow white ring that may be variably pigmented. Unilateral and bilateral

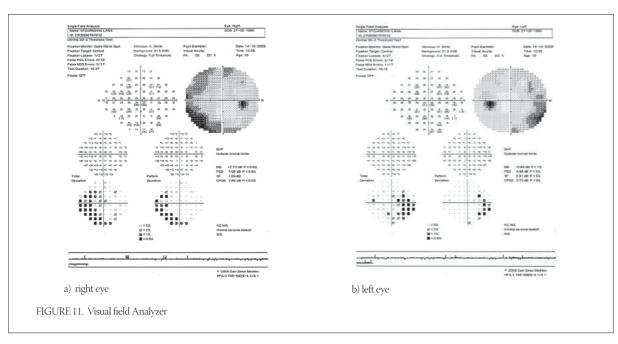

involvement occurs with almost equal frequency (16). Visual acuity in involved eyes may range from normal to no light perception (Table 1). Strabismus is often seen in unilateral cases but in bilateral cases, eyes have a pendular nystagmus due to poor visual acuity. B-scan ultrasonography can demonstrate a small optic nerve. Systemic abnormalities associated with hypoplasia include anencephaly and hydranencephaly and an entity known as septo-optic dysplasia (De Morsier) (7). Some prenatal insults have been linked to optic disc hypoplasia development(17). In two of our patients maternal or gestation, diabetes was proved and in one infection of cytomegalovirus has been detected.

## Optic disc coloboma

Colobomas are congenital or acquired notches, fissures, or defects that are found in the eye. Most commonly, they are congenital and occurs secondary to fautaly closure of the embryonic fissure. The optic nerve alone may be involved, or, more often, the anomaly may be of the retinochoroidal variety. Isolated optic disc coloboma appears as excavation within the nerve head and can range up to 25D in depth and 0,9 disc diameters across. They may be unilateral or bilateral. Visual acuity is minimally or severally affected, depending upon the extent of the lesion (18, 19). Retinochoroidal colobomas are glistering white or yellow defects with distinct borders that oc-

curs inferior or inferonasal to the optic disc (Figure 5). Anteriorly, the defect can extend as far as the iris and produce an inferonasal gap. Colobomas may be associated with systemic abnormalities (18). Among the ocular abnormalities associated with colobomas is retinal detachment rhegmatogenous or non-rhegmatogenous. In our patients, coloboma of optic disc was present at the same time with retinal coloboma without affecting anterior segment. Ultrasound finding is presented as posterior staphyloma (B scan) (Figure 9.) and enlarged ocular bulb (A scan) (Table 2). No systemic abnormalities were detected.

## Morning glory disc anomaly

The morning glory disc anomaly is a congenital excavation of the posterior globe that involves the optic disc. Embryological, morning glory disc anomaly may result from an anomalous; funnel shaped expansion of the disc portion of the optic stalk, which causes the opening of the lumen into the cavity of the optic vesicle to be abnormally large. The distal portion of the stalk does not obliterate the space within the fissure because of the increased dimensions of this space (5, 10, 19). The feature of morning glory disc anomaly is typically. An elevated annular zone surrounds the disc with irregular areas of pigmentation. A white tuft of glial tissue overlies the centre of the disc. The retinal blood vessels arise from the periphery of the disc (Figure 3).

# CONCLUSION

Optic disc abnormalities are not rare condition.

All of these conditions can be unilateral or bilateral.

Visual acuity may be unaffected like in optic disc pit, optic disc drusen, fibre medullares, ect. But during the evolution they may cause a decision in visual acuity like serous retinal detachment in optic disc pit, atrophy or subretinal neovascularisation in optic disc drusen. Some of them like fibre medullares needs only a good diagnose and they do not have any evolution.

Fluorescein angiography and ultrasonography may be crucial diagnostic procedures to discover some of them. It also should be aware that prolonged detachments of retina result in irreversible degenerative changes so laser or vitrectomy procedures should be considered.

### REFERENCES

- (1) Azar N.F., Davis E.A. Embryology of the eye in Yanoff M., Ducker J.S. Ophthalmology second ed. Mosby 2004: 22-27.
- (2) Pulifiato C., Hee M., Schuman J.S., Fujimoto J.G. Diseases of Optic nerve in: Optical chocherence tomography of ocular diseases Elsever 2007; 372-373.
- (3) Jandreck C. Optic nerve head anomalies in Heimann H., Kellner U., Foester H.M. Atlas of Fundus Angiography Thieme Stuttgart. New York, 2006: 166-169.
- (4) Brodsky M.C. Congenital optic Disc Anomalities in Yanoff M, Ducker JS Ophthalmology second ed Mosby, 2004: 1255-1258.
- (5) Milenković S., Jaković N. Optic disc pit Atipical optic disc coloboma. Medical Investigations 2002: 36(3); 29-33.
- (6) Milenković S., Jaković N., Stefanović I. Subretinalna neovascularisation with optic disc drusen. Medical Investigations. 2002;36(1) 2; 49-55.
- (7) Brown G.C., Brown MM Coexistent Optic Nerve and Macular Abnormalities in Yanoff M., Ducker J.S. Ophthalmology second ed Mosby.2004;963-967.
- (8) Brown G.S., Shieds J.A., Goldberg R.E. Congenital Pits of the Optic Nerve Head II. Clinical studies in humans. Ophthalmology 1980; 87:51-65.
- (9) Alimanović-Halilović E., Ibišević M. Congenital optic disc excavatio. Med. Arh. 2007; 61(4): 260-261
- (10) Auw-Headrich C., Staubach F., Witchel H. Optic disc drusen. Surv. Ophtahalmol. 2002; 47:515-532.

- (11) Lee A.G., Zimmerman B. The rate of visual field loss in optic nerve head drusen. Am. J. Ophthalmol. 2005;139(6):1062-1066
- (12) Heimann H., Kellner U., Foester H.M. Disorders of the Optic Nerve Head in Atlas of Fundus Angiography, Thieme Stuttgart. New York, 2006; 166-169
- (13) Niemeijer M., Abramoff M.D., Van Ginneken B. Fast detecting of the optic disc and fovea in color fundus photographs. Medical Imaging 2009; 28(5):775-785.
- (14) Hornby S.J., Adolph S., Gilbert C.E., Dandon C.E., Foster A. Visual acuity in children with coloboma: clinical features and new phenotype classification system. Ophthalmology 2000; 107:511-520.
- (15) Moradian S., Karim S. Unilateral myelinated retinal nerve fiber layer associated with axial myopia, amblyopia and strabismus. J. Ophthal. Vision Res. 2009;4(4): 264-265
- (16) May C.R. Fibre Medullares in the Retina of the RD Mouse: A Case Report: Current Eye Research. 2009; 34: 411-413
- (17) Strömland K., Pinazo Duran M.D. Ophthalmic Involvement in the Fetal Alcohol Syndrome: Clinical and Animal Model Studies. Alcohol & Alcoholism 2002; 37, 1,2-8.
- (18) Duton G.N. Congenital disorders of the optic nerve: excavation and hypoplasia. Eye 2004; 18:1038-1048.
- (19 Presudovs K., Weisinger H.S. Pseudoduolications of the optic nerve head. Optometry. 2000; 71(9):586-590.