COVID-19 associated cranial nerve neuropathy: A systematic review

Josef Finsterer¹*, Fulvio Alexandre Scorza², Carla Alexandra Scorza², Ana Claudia Fiorini³

ABSTRACT

The involvement of cranial nerves is being increasingly recognized in COVID-19. This review aims to summarize and discuss the recent advances concerning the clinical presentation, pathophysiology, diagnosis, treatment, and outcomes of SARS-CoV-2 associated cranial nerve mononeuropathies or polyneuropathies. Therefore, a systematic review of articles from PubMed and Google Scholar was conducted. Altogether 36 articles regarding SARS-CoV-2 associated neuropathy of cranial nerves describing 56 patients were retrieved as per the end of January 2021. Out of these 56 patients, cranial nerves were compromised without the involvement of peripheral nerves in 32 of the patients, while Guillain-Barre syndrome (GBS) with cranial nerve involvement was described in 24 patients. A single cranial nerve was involved either unilaterally or bilaterally in 36 patients, while in 19 patients multiple cranial nerves were involved. Bilateral involvement was more prevalent in the GBS group (n = 11) as compared to the cohort with isolated cranial nerve involvement (n = 5). Treatment of cranial nerve neuropathy included steroids (n = 18), intravenous immunoglobulins (IVIG) (n = 18), acyclovir/valacyclovir (n = 3), and plasma exchange (n = 1). The outcome was classified as "complete recovery" in 21 patients and as "partial recovery" in 30 patients. One patient had a lethal outcome. In conclusion, any cranial nerve can be involved in COVID-19, but cranial nerves VII, VI, and III are the most frequently affected. The involvement of cranial nerves in COVID-19 may or may not be associated with GBS. In patients with cranial nerve involvement, COVID-19 infections are usually mild. Isolated cranial nerve palsy without GBS usually responds favorably to steroids. Cranial nerve involvement with GBS benefits from IVIG.

KEYWORDS: Cranial nerves; nerve conduction; neuropathy, SARS-CoV-2; COVID-19; Guillain Barre syndrome

INTRODUCTION

Since the outbreak of the SARS-CoV-2 pandemic in December 2019 increasing evidence accumulated that not only the central nervous system (CNS) but also the peripheral nervous system (PNS) can be involved in this viral infection most frequently manifesting as lung disease (COVID-19) [1,2]. CNS involvement in COVID-19 includes viral meningitis, viral encephalitis, immune encephalitis, limbic encephalitis, acute, hemorrhagic, necrotizing encephalitis, acute, disseminated encephalomyelitis, transverse myelitis, multiple sclerosis, cerebral vasculitis, ischemic stroke, sinus venous thrombosis, cerebral vasoconstriction syndrome, intracerebral bleeding, or non-aneurysmatic subarachnoid bleeding. Manifestations

Conflict of interest: The authors declare no conflicts of interest.



Funding: The author(s) received no specific funding for this work. ©The Author(s) (2022). This work is licensed under a Creative Commons Attribution 4.0 International License

of PNS involvement in the infection include neuropathy of cranial nerves, neuropathy of peripheral nerves, Guillain Barre syndrome (GBS) with all its subtypes (acute, inflammatory demyelinating polyneuropathy, acute, motor, axonal neuropathy, acute, motor and sensory, axonal neuropathy, Miller-Fisher syndrome, pharyngo-cervico-brachial variant, Bickerstaff encephalitis), myasthenia, myasthenic syndrome, myositis, and rhabdomyolysis [2,3]. Involvement of cranial nerves may occur as mono-neuropathy or polyneuritis cranialis, unilaterally or bilaterally, together with or without the involvement of peripheral nerves, and with or without CNS involvement. In the majority of cases with CNS/PNS involvement, cerebrospinal fluid (CSF) investigations for SARS-CoV-2 RNA are negative, suggesting that immunological reactions are the most common pathophysiological mechanism behind CNS/PNS involvement in COVID-19. Figures about the frequency of CNS/PNS involvement in COVID-19 are hardly available. This review aims to summarize and discuss previous and recent advances in the clinical presentation, pathophysiology, diagnosis, treatment, and outcome of SARS-CoV-2 associated neuropathies of cranial nerves.

MATERIALS AND METHODS

A literature review in the databases PubMed and Google Scholar using the search terms "neuropathy," "cranial nerves," "optic nerve," "olfactory nerve," "oculomotor nerve," "trochlear

¹Clinic Landstrasse, Messerli Institute, Vienna, Austria ²Department of Neuroscience, Federal University of São

Paulo/Paulista School of Medicine

³Department of Speech Therapy, Pontifical Catholic University of São Paulo, Paulista School of Medicine/Federal University of São Paulo, São Paulo, Brazil

^{*}Corresponding author: Joseph Finsterer, Clinic Landstrasse, Messerli Institute, Vienna, Austria. E-mail: fifigs1@yahoo.de

DOI: https://doi.org/10.17305/bjbms.2021.6341

Submitted: 24 July 2021/Accepted: 05 August 2021/ Published Online: 11 August 2021

nerve," "trigeminal nerve," "abducens nerve," "facial nerve," "acoustic nerve," "vestibulo-cochlear nerve," "glossopharyngeal nerve," "vagal nerve," "accessory nerve," "hypoglossal nerve," and "nerves" together with "SARS-CoV-2," "COVID-19," and "coronavirus" was conducted. In addition, reference lists were checked for further articles meeting the search criteria. Included were articles which met the search criteria, reported original data (cases, case series), and were available as full articles. Excluded were articles available only as an abstract, proceedings, or review articles. Articles were also excluded because of limited data or absence of original data. Only articles in English were considered.

RESULTS

Altogether 36 articles about SARS-CoV-2 associated neuropathy of cranial nerves describing 56 patients were retrieved as per the end of January 2021 (Figure 1) [4-39]. In 32 patients only cranial nerves without the involvement of peripheral nerves were affected (Table 1). In 24 patients GBS with involvement of cranial nerves were described (Table 1). Age, reported in 55 patients, ranged from 5 to 76 years (Table 1). Thirty-two patients were male and 23 were female (Table 1). In one patient gender was not reported (Table 1). There was female preponderance in the cohort with isolated cranial nerve involvement and vice versa male preponderance in the GBS cohort (Table 1). In 36 patients, a single cranial nerve was involved in 19 patients multiple cranial nerves were affected. In a single patient, the nerve involved was not specified (Table 1). In 15 patients one or more cranial nerves were bilaterally involved. Bilateral involvement was more prevalent in the GBS group as compared to the cohort with isolated cranial nerve involvement. Cerebral imaging was carried out in 38 patients and cranial nerve lesions were found in 20 of them (Table 1). Cerebral lesions were found in only two patients of whom one also had a cranial nerve lesion (Table 1). Cerebral imaging was normal in 17 patients (Table 1). Cranial nerve I was involved in three patients (Table 2), but several patients with anosmia were not included as the cause of anosmia remained elusive. Cranial nerve II was involved in seven patients, interestingly in none of the GBS group (Table 1). Cranial nerve III was compromised in 15 patients (Table 2). The trochlear nerve was involved in a single patient. The trigeminal nerve was compromised in 6 patients. Cranial nerve VI was involved in 17 patients (Table 2). The facial nerve was compromised in 29 patients. Cranial nerve VIII was damaged in two patients. Cranial nerves IX and X were injured in five patients each. Involvement of cranial nerve XI has not been reported. The hypoglossal nerve was compromised in 4 patients (Table 2). Treatment of cranial nerve neuropathy was reported in 52 cases and included steroids (n = 18), intravenous immunoglobulins (IVIG) (n = 18), acyclovir/valacyclovir (n = 3, two in combination with steroids), and plasma exchange (n = 1). Supportive measures were applied in four patients. Ten patients did not receive any treatment (Table 1). Therapy was not reported in four patients. The outcome was classified as "complete recovery" (complete resolution of cranial nerve impairment at the time of discharge or last follow-up) in 21 patients and as "partial recovery" (incomplete function of the compromised cranial nerve at the time

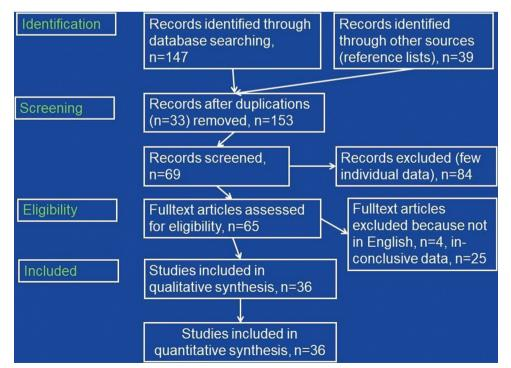

FIGURE 1. Flow chart detailing the search protocol and the results after application of inclusion and exclusion criteria.

Josef Finsterer, et al.: SARS-CoV-2 associated cranial nerve neuropathy

TABLE 1. COVID-19 pati	ients manifesting with	involvement of a single or	multiple cranial nerves
------------------------	------------------------	----------------------------	-------------------------

\ge	Sex	SOC	SCT	ACN	CSF	Imaging	STC	OCNN	Reference
	ıt GBS								
41	F	Mild	NR	Ι	NR	CNL	None	Anosmia	[4]
27	F	Mild	NR	II	NR	CNL	Steroids	PR	[4]
25	F	Mild	NR	VI, VII	NR	Pons lesion	Steroids	CR	[4]
30	F	Mild	NR	VII	NR	CNL	Steroids	CR	[4]
33	М	Mild	NR	VII bil	NR	CNL	Steroids	CR	[4]
44	М	Mild	NR	II bil	Normal	CNL	Steroids	CR	[5]
24	F	Mild	CLQ, AZM	III	NR	Not done	None	CR	[6]
58	М	Mild	RDV, steroids	V, VII, IX, X	NR	Normal	Valacyclovir	PR	[7]
5	М	NR	NR	VII bil, XII	NR	CNL	NR	NR	[8]
32	F	Mild	AZM, steroids	II, III	Normal		Steroids	CR	[9]
43	F	Mild	NR	VII	NR	Normal	Steroids	PR	[10]
25	F	Mild	NR	VII	Normal	Normal	Steroids, ACV	CR	[10]
33	F	Mild	NR	VII VII	NR	Not done	Steroids, ACV	PR	[10]
	г F								
26		Mild	NR	VII	Normal	CNL	Steroids	CR	[10]
50	F	Mild	NR	VII	Normal	Normal	Steroids	PR	[10]
38	F	Mild	NR	VII	Normal	Normal	Supportive	CR	[10]
39	F	Mild	NR	VII	Normal	Normal	Steroids	CR	[10]
34	М	Mild	NR	VII	Normal		Steroids	CR	[10]
69	М	Severe	TLM, MV	V, VII, IX, X, XII	NR	Normal	Rehabilitation	PR	[11]
15	М	Mild	NR	II, NMO	Normal	CNL	Steroids	PR	[12]
60	F	Mild	CLQ, LPV	II	NR	Not done	Steroids	PR	[13]
~45	F	NR	NR	VIII	NR	NR	NR	NR	[14]
35	F	Mild	Favipiravir	VII	Normal	Not done	Maoto	CR	[15]
~55	F	Mild	NONE	II	NR	Normal	None	CR	[16]
54	M	Severe	MV	I	NR	Not done	NR	Death	[17]
71	F	Mild	CLQ	VI	Normal		None	PR	[17]
20	M	Mild	NR	VII bil	Normal	Not done	Steroids	PR	[10]
43	F	Mild	NR	VI	NR	Normal	None	NR	[20]
52	М	Mild	NR	VI	NR	Not done	None	CR	[20]
NR	NR	Mild	CLQ	VI	NR	CNL	None	CR	[21]
32	М	Mild	CLQ	VI	NR	CNL	None	PR	[22]
26	М	Mild	NR	II bil	55/3	CNL, WML	Steroids	PR	[23]
Vith G	BS								
65	М	Mild	NR	VII bil, GBS	DCA	CNL	IVIG	PR	[4]
9	М	NR	NR	III, VI bil, VII, VIII, GBS	NR	CNL	NR	NR	[8]
26	М	N 4:1-1	NR		NID	CNU	NUC	DD	[10]
36	М	Mild		III, VI bil, GBS	NR	CNL	IVIG	PR	[18]
58	М	Mild	AZM, CTA	VII bil, GBS	DCA	CNL	IVIG	PR	[24]
~65	F	mild	NR	VII bil, GBS	DCA	CNL	IVIG	PR	[14]
72	М	Severe	CLQ, MV, TLM, oseltamivir, darunavir, steroid	VII, GBS	DCA	Not done	IVIG	PR	[25]
49	F	Mild	CLQ, steroids, LPV, RTN	III, V, VI, VII, GBS	DCA	Not done	IVIG	PR	[25]
76	M	Mild	CLQ, TLM, oseltamivir, darunavir,		DCA	Not done	IVIG	PR	[25]
26	M	NID	steroid	III MEC	NID	CNU	D/IC	DD	[01]
36	М	NR	CLQ	III, MFS	NR	CNL	IVIG	PR	[21]
50	М	Mild	NR	I, III, V, VII, MFS	DCA	Normal	IVIG	PR	[26]
39	М	Mild	NR	VI bil, MFS	DCA	Normal	Acetaminophen	CR	[26]
61	М	Mild	CLQ. LPV, RTN	VII bil, MFS	NR	Normal	Steroids	CR	[27]
36	М	Mild	CLQ	III, VI, MFS	NR	CNL	IVIG	PR	[28]
51	F	Mild	NR	VI, VII bil, GBS	DCA	Not done	IVIG	PR	[29]
45	М	Severe	MV	III, IV, VI, GBS	Normal	Normal	IVIG	PR	[30]
55	М	Mild	NR	MFS	Normal	Not done	IVIG	PR	[31]
49	М	Severe	CLO, RTV, LPV, MV	VII, IX, X, XII, PCB	DCA	Normal	None	PR	[32]
63	M	Mild	None	III bil, VI bil, MFS	DCA	Normal	None	CR	[33]
			None			Not done	IVIG		
61	M	Mild		III, VI, MFS	DCA			CR	[34]
21	M	Mild	NR CLOLENVETNINUV	VII bil, GBS	NR	CNL	Plasma exch	CR	[35]
55	М	Severe	CLQ, LPV, RTN, MV	III, V, IX, X, XII, GBS	OCB	Not done	IVIG	PR	[36]
54	М	Mild	AZM, steroids, CLQ, MV	III bil, VI bil, VII bil, GBS		Not done	IVIG	PR	[37]
50	М	Severe	MV	III, IV, VI, IX, X, MFS	DCA	Normal	IVIG	PR	[38]
	F	Mild	CLQ, LPV, RTN	III, V, MFS	DCA	Not done	IVIG	CR	[39]

ACN: Cranial nerve involved; CAN: Acyclovir; AZM: Azithromycin; CLQ: Chloroquine; CNL: Cranial nerve lesion; CR: Complete recovery; CSF: Cerebrospinal fluid abnormalities; CFTA: Ceftriaxone; DCA: Dissociation cyto-albuminique; GBS: Guillain-Barre syndrome; IVIG: Intravenous immunoglobulins; LPV: Lopinavir; MFS: Miller Fisher syndrome; MV: Mechanical ventilation; NMO: Neuromyelitis optica; NR: Not reported; OCB: Positive oligoclonal bands; OCNN: Outcome of cranial nerve neuropathy; PCB: Pharyngeal-cervical-brachial variant of Guillain Barré syndrome; PR: Partial recovery; RDV: Remdesivir; RTN: Ritonavir; SCT: Specific treatment of COVID-19; SOC: Severity of the COVID-19 infection (asymptomatic; mild; non-invasive ventilation; mechanical ventilation); STC: Specific treatment of cranial nerve neuropathy; TLM: Tocilizumab; WML: White matter lesion

TABLE 2. Number of COVID-19 patients with isolated cranial nerve involvement and GBS with cranial nerve involvement for each of the 12 cranial nerves

Cranial nerve	Isolated	Bilateral	GBS	Bilateral	Total	Bilateral
Ι	2	0	1	0	3	0
II	7	2	0	0	7	2
III	2	0	13	2	15	2
IV	0	0	1	0	1	0
V	2	0	4	0	6	0
VI	6	0	11	5	17	5
VII	16	3	13	7	29	10
VIII	1	0	1	0	2	0
IX	2	0	3	0	5	0
Х	2	0	3	0	5	0
XI	0	0	0	0	0	0
XII	2	0	2	0	4	0

GBS: Guillain-Barre syndrome

of discharge or last follow-up) in 30 patients. Only a single patient died. In four patients, the outcome was not reported.

An illustrative case of cranial nerve involvement in COVID-19 was recently reported by Gogia et al. [7]. A 58-yearsold male with mild COVID-19 developed left facial numbness, left facial dribbling, and mild "dysphagia" 4 days after onset of the viral infection [7]. Clinical exam revealed hypoesthesia in the distribution of the left trigeminal nerve and left facial palsy but excluded involvement of cranial nerves IX and X [7]. Cerebral MRI with contrast medium was non-informative. The patient refused CSF investigations. Facial and trigeminal nerve impairment partially resolved under valacyclovir during 7 days (Table 1) [7].

DISCUSSION

This review shows that involvement of cranial nerves in the setting of COVID-19 infection is not rare and may be associated with GBS. Cranial nerves most frequently involved are cranial nerves VII, VI, and III manifesting as hypogeusia/ageusia, facial palsy, or ophthalmoparesis. COVID-19 in patients with associated cranial nerve involvement is usually mild but in patients with severe COVID-19 requiring mechanical ventilation, involvement of cranial nerves, and in particular GBS, may be missed. CSF investigations are usually normal in COVID-19 patients with isolated involvement of cranial nerves but show dissociation cyto-albuminique (DCA) or positive oligoclonal bands (OCB) in patients with GBS and concomitant cranial nerve involvement (Table 1). The majority of cases with isolated cranial nerve involvement benefit from steroids, whereas GBS cases with cranial nerve involvement benefit from IVIG. The outcome in isolated cases is usually fair with more patients reaching complete recovery than partial recovery. On the contrary, GBS patients with cranial nerve involvement more

frequently achieve partial recovery as compared to complete recovery.

The pathophysiology of cranial nerve involvement remains elusive but it can be speculated that involvement of a cranial nerve results from the uptake of the virus into the intracellular space of neurons at a distal location followed by retrograde transport of the virus particles to the brain. An argument for this hypothesis is that in an autopsy study of 43 patients deceased from COVID-19 SARS-CoV-2 viral proteins were detected in cranial nerves originating from the lower brainstem and in isolated brainstem cells [40]. Furthermore, virus particles have been repeatedly found in neurons but also axons of cranial nerves in other autopsy studies [17]. Experimental studies indicate that SARS-CoV-2 indeed migrates retro-gradually within axons of cranial nerves to the CNS [41].

Whether anosmia/hyposmia and ageusia/hypogeusia are truly attributable to the involvement of cranial nerves I, VII, IX, and X, respectively, in each case is unknown, since only a small portion of these patients undergoes investigations of cranial nerve involvement and since it is conceivable that ageusia or anosmia results rather from the affection of appropriate receptors in mucous membranes than of the nerve. However, if the virus goes intercellularly, it is quite likely that the cranial nerves most frequently involved in COVID-19 are cranial nerves I, VII, IX, and X, as the prevalence of hyposmia/anosmia and hypogeusia/ageusia is high in several studies. Anyhow, as long as anosmia and hypogeusia are not confirmed by MRI or other means, they may not be classified as involvement of appropriate cranial nerves. Involvement of cranial nerves I should be diagnosed only if imaging demonstrates affection of the olfactory bulb or the fila olfactoria or if autopsy demonstrates the virus within olfactory neurons. If retrograde migration of the virus along olfactory or gustatory pathways can be confirmed, the frequency of cranial nerves I, VII, IX, and X needs to be re-assessed.

A second hypothesis explaining cranial nerve involvement relies on the assumption that immunological reactions against the virus secondarily affect neuronal structures due to epitope mimicry as in GBS. Arguments in favor of the radiculitis hypothesis are that cranial nerve involvement frequently occurs in patients with GBS and that patients with GBS and cranial nerve involvement may present with DCA or positive OCB on CSF investigations. An argument against the radiculitis hypothesis, however, is that imaging studies hardly revealed impairment of proximal portions of cranial nerves clinically involved in COVID-19. Interestingly, patients have been reported in whom MRI revealed enhancement of cranial nerves without corresponding clinical abnormalities [8]. Absence of cranial nerve II involvement in GBS patients could be explained by classification of the optic nerve as part of the CNS and not as cranial nerve. Whether involvement

of the optic nerve in COVID-19 favours the development of demyelinating disease remains elusive but several cases with SARS-CoV-2 associated optic neuritis have been reported since the end of January 2021. Long-term evaluation of these patients is crucial to assess if SARS-CoV-2 triggers multiple sclerosis or neuromyelitis optica. As soon as a cranial nerve lesion becomes evident on a clinical exam in a patient with COVID-19 cerebral imaging is mandatory.

A third hypothesis explaining the involvement of cranial nerves in COVID-19 relies on the assumption that drugs given to treat COVID-19 could exhibit neurotoxic side effects particularly damaging cranial nerves. Drugs known to cause neuropathy and frequently given to COVID-19 patients include daptomycin [42], linezolid [43], lopinavir [44], ritonavir [45], hydro-chloroquine [46], cisatracurium [47], clindamycin [48], tocilizumab [49], and glucocorticoids [50]. An argument in favor of hypothesis three is that linezolid can cause optic and auditory nerve neuropathy [51, 52]. An argument against hypothesis three, however, is that COVID-19 in patients with cranial nerve involvement is usually mild and does not require aggressive treatment with any of the neurotoxic compounds. To which degree tocilizumab contributed to the development of cranial nerve palsies in the three patients who received it [11,25], remains speculative.

Treatment of cranial nerve involvement relies on the application of anti-COVID-19 drugs and more specifically on the application of steroids, particularly in patients with isolated cranial nerve involvement, of IVIG, particularly in patients with GBS and cranial nerve involvement, and of plasma exchange in single cases with GBS and cranial nerve involvement. In single cases virostatics, such as acyclovir or valacyclovir, were tried with limited effect. Recently, stimulation of cranial nerves was suggested to be used for therapeutic purposes of COVID-19 [53]. In patients with severe COVID-19 under mechanical ventilation, transcutaneous, non-invasive vagal nerve stimulation has been shown to improve lung functions [53].

Limitations of the review were that detailed individual data from several studies were not available. In a retrospective study of 50 COVID-19 patients, five patients with ophthal-moparesis and two patients with facial palsy were reported. Unfortunately, no detailed individual data were provided for these patients, why they were not included in the present evaluation [54]. In a retrospective study of 841 COVID-19 patients, optic neuritis was reported in a single patient [55]. For this particular patient, no individual data were provided. Lin et al. reported four patients with olfactory bulb abnormalities on MRI but did not present details required to be included in Table 1 [21]. The patient with anosmia and motor deficits reported by Aragão et al. (patient-2) [56] was not included as a work-up for GBS, respectively, neuropathy is missing and

delineation between cranial nerve involvement plus GBS or only cranial nerve involvement is not feasible.

CONCLUSION

This review shows that all cranial nerves can be involved in COVID-19 but most frequently cranial nerves VII, VI, and III. Involvement of cranial nerves in COVID-19 may go along with or without GBS. As per the end of January 2021, 32 patients with isolated cranial nerve involvement and 24 patients with GBS and involvement of cranial nerves were reported. Cerebral imaging in patients with cranial nerve involvement is crucial as it may demonstrate a lesion not only in clinically affected but also clinically unaffected cranial nerves. In patients with cranial nerve involvement COVID-19 infections are usually mild. Isolated cranial nerve palsy without GBS usually responds favorably to steroids. GBS with cranial nerve involvement benefits from IVIG.

REFERENCES

- Cabañes-Martínez L, Villadóniga M, González-Rodríguez L, Araque L, Díaz-Cid A, Ruz-Caracuel I, et al. Neuromuscular involvement in COVID-19 critically ill patients. Clin Neurophysiol 2020;131(12):2809-16.
 - https://doi.org/10.1016/j.clinph.2020.09.017.
- [2] Paliwal VK, Garg RK, Gupta A, Tejan N. Neuromuscular presentations in patients with COVID-19. Neurol Sci 2020;41(11):3039-56. https://doi.org/10.1007/s10072-020-04708-8.
- [3] Maury A, Lyoubi A, Peiffer-Smadja N, de Broucker T, Meppiel E. Neurological manifestations associated with SARS-CoV-2 and other coronaviruses: A narrative review for clinicians. Rev Neurol (Paris) 2020;2002;30732-3. https://doi.org/10.1016/j.neurol.2020.10.001.
- [4] Corrêa DG, da Cruz LC Jr., Lopes FC, Rangel CC, de Araújo Henriques Tessarollo AL, Coelho KC, et al. Magnetic resonance imaging features of COVID-19-related cranial nerve lesions. J Neurovirol 2021;27(1):171-7.

https://doi.org/10.1007/s13365-020-00934-0.

- [5] Sawalha K, Adeodokun S, Kamoga GR. COVID-19-induced acute bilateral optic neuritis. J Investig Med High Impact Case Rep 2020;8:2324709620976018. https://doi.org/10.1177/2324709620976018.
- [6] Belghmaidi S, Nassih H, Boutgayout S, El Fakiri K, El Qadiry R, Hajji I, et al. Third cranial nerve palsy presenting with unilateral diplopia and strabismus in a 24-year-old woman with COVID-19. Am J Case Rep. 2020;21:e925897. https://doi.org/10.12659/ajcr.925897.
- [7] Gogia B, Guevara AG, Rai PK, Fang X. A case of COVID-19 with multiple cranial neuropathies. Int J Neurosci2020;2020:1-3.
- [8] Lindan CE, Mankad K, Ram D, Kociolek LK, Silvera VM, Boddaert N, et al. Neuroimaging manifestations in children with SARS-CoV-2 infection: A multinational, multicentre collaborative study. Lancet Child Adolesc Health 2020;2020:30362-X.
- [9] Raharimanantsoa OL, Razakarivony FA, Andriamiadanalisoa AO, Rajaona RA, Rakotoarisoa R, Randrianarimanana SE, et al. Multinévrite oculaire dans le cadre d'une infection COVID-19 Multiple infectious cranial nerve palsies in COVID-19. J Fr Ophtalmol 2020;43(10):e351-3.

https://doi.org/10.1016/j.jfo.2020.08.001.

[10] Lima MA, Silva MT, Soares CN, Coutinho R, Oliveira HS, Afonso L, et al. Peripheral facial nerve palsy associated with COVID-19. J Neurovirol 2020;26(6):941-4.

https://doi.org/10.1007/s13365-020-00912-6.

[11] Cavalagli A, Peiti G, Conti C, Penati R, Vavassori F, Taveggia G. Cranial nerves impairment in post-acute oropharyngeal dysphagia after COVID-19: A case report. Eur J Phys Rehabil Med 2020;56(6):853-7.

https://doi.org/10.23736/s1973-9087.20.06452-7.

- [12] de Ruijter NS, Kramer G, Gons RA, Hengstman GJ. Neuromyelitis optica spectrum disorder after presumed coronavirus (COVID-19) infection: A case report. Mult Scler Relat Disord 2020;46:102474. https://doi.org/10.1016/j.msard.2020.102474.
- [13] Benito-Pascual B, Gegúndez JA, Díaz-Valle D, Arriola-Villalobos P, Carreño E, Culebras E, et al. Panuveitis and optic neuritis as a possible initial presentation of the novel coronavirus disease 2019 (COVID-19). Ocul Immunol Inflamm 2020;28(6):922-5. https://doi.org/10.1080/09273948.2020.1792512.
- [14] Klironomos S, Tzortzakakis A, Kits A, Öhberg C, Kollia E, Ahoromazdae A, et al. Nervous system involvement in coronavirus disease 2019: Results from a retrospective consecutive neuroimaging cohort. Radiology 2020;297(3):E324-34. https://doi.org/10.1148/radiol.2020202791.
- [15] Homma Y, Watanabe M, Inoue K, Moritaka T. Coronavirus disease-19 pneumonia with facial nerve palsy and olfactory disturbance. Intern Med 2020;59(14):1773-5. https://doi.org/10.2169/internalmedicine.5014-20.
- [16] Selvaraj V, Sacchetti D, Finn A, Dapaah-Afriyie K. Acute vision loss in a patient with COVID-19. R I Med J (2013) 2020;103(6):37-8. https://doi.org/10.1101/2020.06.03.20112540.
- [17] Bulfamante G, Chiumello D, Canevini MP, Priori A, Mazzanti M, Centanni S, Felisati G. First ultrastructural autoptic findings of SARS Cov-2 in olfactory pathways and brainstem. Minerva Anestesiol 2020;86(6):678-9.

https://doi.org/10.23736/s0375-9393.20.14772-2.

[18] Dinkin M, Gao V, Kahan J, Bobker S, Simonetto M, Wechsler P, et al. COVID-19 presenting with ophthalmoparesis from cranial nerve palsy. Neurology 2020;95(5):221-3.

https://doi.org/10.1212/wnl.000000000009700.

- [19] Muras AC, Carmona-Abellán MM, Fernández AC, Valiente JM, Méndez LA, García-Moncó JC. Bilateral facial nerve palsy associated with COVID-19 and Epstein-Barr virus co-infection. Eur J Neurol 2021;28(1):358-60.
- https://doi.org/10.1111/ene.14561.
- [20] Greer CE, Bhatt JM, Oliveira CA, Dinkin MJ. Isolated cranial nerve 6 palsy in 6 patients with COVID-19 infection. J Neuroophthalmol 2020;40(4):520-2.

https://doi.org/10.1097/wno.00000000001146.

- [21] Lin E, Lantos JE, Strauss SB, Phillips CD, Campion TR Jr., Navi BB, et al. Brain imaging of patients with COVID-19: Findings at an academic institution during the height of the outbreak in New York city. AJNR Am J Neuroradiol 2020;41(11):2001-8. https://doi.org/10.3174/ajnr.a6793.
- [22] Falcone MM, Rong AJ, Salazar H, Redick DW, Falcone S, Cavuoto KM. Acute abducens nerve palsy in a patient with the novel coronavirus disease (COVID-19). J AAPOS 2020;24(4):216-7. https://doi.org/10.1016/j.jaapos.2020.06.001.
- [23] Zhou S, Jones-Lopez EC, Soneji DJ, Azevedo CJ, Patel VR. Myelin oligodendrocyte glycoprotein antibody-associated optic neuritis and myelitis in COVID-19. J Neuroophthalmol 2020;40(3):398-402. https://doi.org/10.1097/wn0.0000000001049.
- [24] Chan JL, Ebadi H, Sarna JR. Guillain-Barré syndrome with facial Diplegia related to SARS-CoV-2 infection. Can J Neurol Sci 2020;47(6):852-4.

https://doi.org/10.1017/cjn.2020.106.

[25] Manganotti P, Bellavita G, D'Acunto L, Tommasini V, Fabris M, Sartori A, et al. Clinical neurophysiology and cerebrospinal liquor analysis to detect Guillain-Barré syndrome and polyneuritis cranialis in COVID-19 patients: A case series. J Med Virol 2021;93(2):766-74.

https://doi.org/10.1002/jmv.26289.

[26] Gutiérrez-Ortiz C, Méndez-Guerrero A, Rodrigo-Rey S, San

Pedro-Murillo E, Bermejo-Guerrero L, Gordo-Mañas R, et al. Miller Fisher syndrome and polyneuritis cranialis in COVID-19. Neurology 2020;95(5):e601-5.

https://doi.org/10.1212/wnl.000000000009619.

- [27] Caamaño DS, Beato RA. Facial diplegia, a possible atypical variant of Guillain-Barré syndrome as a rare neurological complication of SARS-CoV-2. J Clin Neurosci 2020;77:230-2. https://doi.org/10.1016/j.jocn.2020.05.016.
- [28] Lantos JE, Strauss SB, Lin E. COVID-19-associated Miller Fisher syndrome: MRI findings. AJNR Am J Neuroradiol 2020;41(7):1184-6. https://doi.org/10.3174/ajnr.a6609.
- [29] Reyes-Bueno JA, García-Trujillo L, Urbaneja P, Ciano-Petersen NL, Postigo-Pozo MJ, Martínez-Tomás C, et al. Miller-Fisher syndrome after SARS-CoV-2 infection Eur J Neurol 2020;27(9):1759-61. https://doi.org/10.1111/ene.14383.
- [30] Lowery MM, Malik MT, Seemiller J, Tsai CS. Atypical variant of Guillain Barre syndrome in a patient with COVID-19. J Crit Care Med (Targu Mures) 2020;6(4):231-6. https://doi.org/10.2478/jccm-2020-0038.
- [31] Garnero M, Del Sette M, Assini A, Beronio A, Capello E, Cabona C, et al. COVID-19-related and not related Guillain-Barré syndromes share the same management pitfalls during lock down: The experience of Liguria region in Italy. J Neurol Sci 2020;418:117114. https://doi.org/10.1016/j.jns.2020.117114.
- [32] Liberatore G, De Santis T, Doneddu PE, Gentile F, Albanese A, Nobile-Orazio E. Clinical reasoning: A case of COVID-19associated pharyngeal-cervical-brachial variant of Guillain-Barré syndrome. Neurology 2020;95(21):978-83.
 - https://doi.org/10.1212/wnl.000000000010817.
- [33] Ray A. Miller Fisher syndrome and COVID-19: Is there a link? BMJ Case Rep 2020;13(8):e236419. https://doi.org/10.1136/bcr-2020-236419.
- [34] Senel M, Abu-Rumeileh S, Michel D, Garibashvili T, Althaus K, Kassubek J, et al. Miller-Fisher syndrome after COVID-19: Neurochemical markers as an early sign of nervous system involvement. Eur J Neurol 2020;27(11):2378-80.
- https://doi.org/10.1111/ene.14473.
- [35] Hutchins KL, Jansen JH, Comer AD, Scheer RV, Zahn GS, Capps AE, et al. COVID-19-associated bifacial weakness with paresthesia subtype of Guillain-Barré syndrome. AJNR Am J Neuroradiol 2020;41(9):1707-11. https://doi.org/10.3174/ajnr.a6654.
- [36] Assini A, Benedetti L, Di Maio S, Schirinzi E, Del Sette M. New clinical manifestation of COVID-19 related Guillain-Barrè syndrome highly responsive to intravenous immunoglobulins: Two Italian cases. Neurol Sci 2020;41(7):1657-8. https://doi.org/10.1007/s10072-020-04484-5.
- [37] Rana S, Lima AA, Chandra R, Valeriano J, Desai T, Freiberg W, et al. Novel coronavirus (COVID-19)-associated Guillain-Barré syndrome: Case report. J Clin Neuromuscul Dis 2020;21(4):240-2. https://doi.org/10.1097/cnd.00000000000309.
- [38] Kajani S, Kajani R, Huang CW, Tran T, Liu AK. Miller Fisher syndrome in the COVID-19 era a novel target antigen calls for novel treatment. Cureus 2021;13(1):e12424. https://doi.org/10.7759/cureus.12424.
- [39] Manganotti P, Pesavento V, Stella AB, Bonzi L, Campagnolo E, Bellavita G, et al. Miller Fisher syndrome diagnosis and treatment in a patient with SARS-CoV-2. J Neurovirol 2020;26(4):605-6. https://doi.org/10.1007/s13365-020-00858-9.
- [40] Matschke J, Lütgehetmann M, Hagel C, Sperhake JP, Schröder AS, Edler C, et al. Neuropathology of patients with COVID-19 in Germany: A post-mortem case series. Lancet Neurol 2020;19(11):919-29.

https://doi.org/10.1016/s1474-4422(20)30308-2.

[41] Baig AM. Covert pathways to the cranial cavity: Could these be potential routes of SARS-CoV-2 to the brain? ACS Chem Neurosci 2020;11(20):3185-7.

https://doi.org/10.1021/acschemneuro.ocoo604.

[42] Kushlaf HA. Emerging toxic neuropathies and myopathies. Neurol Clin 2011;29(3):679-87.

https://doi.org/10.1016/j.ncl.2011.05.009.

[43] Pilania RK, Arora A, Agarwal A, Jindal AK, Aggarwal K, Krishnan G, et al. Linezolid-induced mitochondrial toxicity presenting as retinal nerve fiber layer microcysts and optic and peripheral neuropathy in a patient with chronic granulomatous disease. Retin Cases Brief Rep 2021;15(3):224-9.

https://doi.org/10.1097/icb.000000000000777.

[44] Khanlou H, Valdes-Sueiras M, Farthing C. Peripheral neuropathy induced by Lopinavir-Saquinavir-ritonavir combination therapy in an HIV-infected patient. J Int Assoc Physicians AIDS Care (Chic) 2007;6(3):155.

https://doi.org/10.1177/1545109707302756.

- [45] Lorber M. A case of possible darunavir/ritonavir-induced peripheral neuropathy: Case description and review of the literature. J Int Assoc Provid AIDS Care 2013;12(3):162-5. https://doi.org/10.1177/2325957412471993.
- [46] Becerra-Cuñat JL, Coll-Cantí J, Gelpí-Mantius E, Ferrer-Avellí X, Lozano-Sánchez M, Millán-Torné M, et al. Miopatía y neuropatía inducida por cloroquina: tetraparesia progresiva con arreflexia que simula una polirradiculoneuropatía. A propósito de dos casos Chloroquine-induced myopathy and neuropathy: Progressive tetraparesis with areflexia that simulates a polyradiculoneuropathy. Two case reports. Rev Neurol 2003;36(6):523-6. https://doi.org/10.33588/rn.3606.2002407.
- [47] Fodale V, Praticò C, Girlanda P, Baradello A, Lucanto T, Rodolico C, et al. Acute motor axonal polyneuropathy after a cisatracurium infusion and concomitant corticosteroid therapy. Br J Anaesth 2004;92(2):289-93.

https://doi.org/10.1093/bja/aeho40.

- [48] Thomas RJ. Neurotoxicity of antibacterial therapy. South Med J 1994;87(9):869-74.
- [49] Sugiura F, Kojima T, Oguchi T, Urata S, Yuzawa Y, Sakakibara A, *et al.* A case of peripheral neuropathy and skin ulcer in a patient with rheumatoid arthritis after a single infusion of tocilizumab.

Mod Rheumatol 2009;19(2):199-203. https://doi.org/10.3109/s10165-008-0132-2.

- [50] Zorowitz RD. ICU-acquired weakness: A rehabilitation perspective of diagnosis, treatment, and functional management. Brust 2016;150(4):966-71.
- [51] Xerri, O., Lemaire, B., Nasser, G., Rousseau-Huvey, B., Labetoulle, M., & Rousseau, A. (2015). Neuropathie optique toxique grave liée au linézolide [Severe linezolid-induced toxic optic neuropathy]. *Journal francais dophtalmologie*, 38(3), e55–e58. https://doi.org/10.1016/j.jfo.2014.05.020
- [52] Brennan, K., Jones, B. L., & Jackson, L. (2009). Auditory nerve neuropathy in a neonate after linezolid treatment. *The Pediatric infectious disease journal*, 28(2), 169. https://doi.org/10.1097/INE.ob013e31818fd8f5
- [53] Bara GA, de Ridder D, Maciaczyk J. Can neuromodulation support the fight against the COVID19 pandemic? Transcutaneous non-invasive vagal nerve stimulation as a potential targeted treatment of fulminant acute respiratory distress syndrome. Med Hypotheses 2020;143:110093. https://doi.org/10.1016/j.mehy.2020.110093.
- [54] Pinna P, Grewal P, Hall JP, Tavarez T, Dafer RM, Garg R, et al. Neurological manifestations and COVID-19: Experiences from a tertiary care center at the Frontline. J Neurol Sci 2020;415:116969. https://doi.org/10.1016/j.jns.2020.116969.
- [55] Romero-Sánchez CM, Díaz-Maroto I, Fernández-Díaz E, Sánchez-Larsen Á, Layos-Romero A, García-García J, et al. Neurologic manifestations in hospitalized patients with COVID-19: The ALBACOVID registry. Neurology 2020;95(8):e1060-70. https://doi.org/10.1212/wnl.000000000009937.
- [56] Aragão MF, Leal MC, Filho OQ, Fonseca TM, Valença MM. Anosmia in COVID-19 associated with injury to the olfactory bulbs evident on MRI. AJNR Am J Neuroradiol 2020;41(9):1703-6. https://doi.org/10.3174/ajnr.a6675.

Related articles published in BJBMS

1. SARS-CoV-2 infection of the nervous system: A review of the literature on neurological involvement in novel coronavirus disease (COVID-19)

Alvin Oliver Payus et al., BJBMS, 2020

2. Sustained seroprevalence of SARS-CoV-2 antibodies one year after infection: one of the first COVID-19 cluster cases in Bosnia and Herzegovina

Božo Šušak et al., BJBMS, 2020